

3-Classify the injury



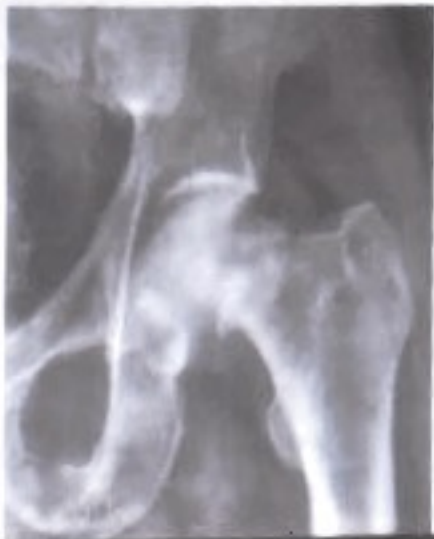

4-Treatment?



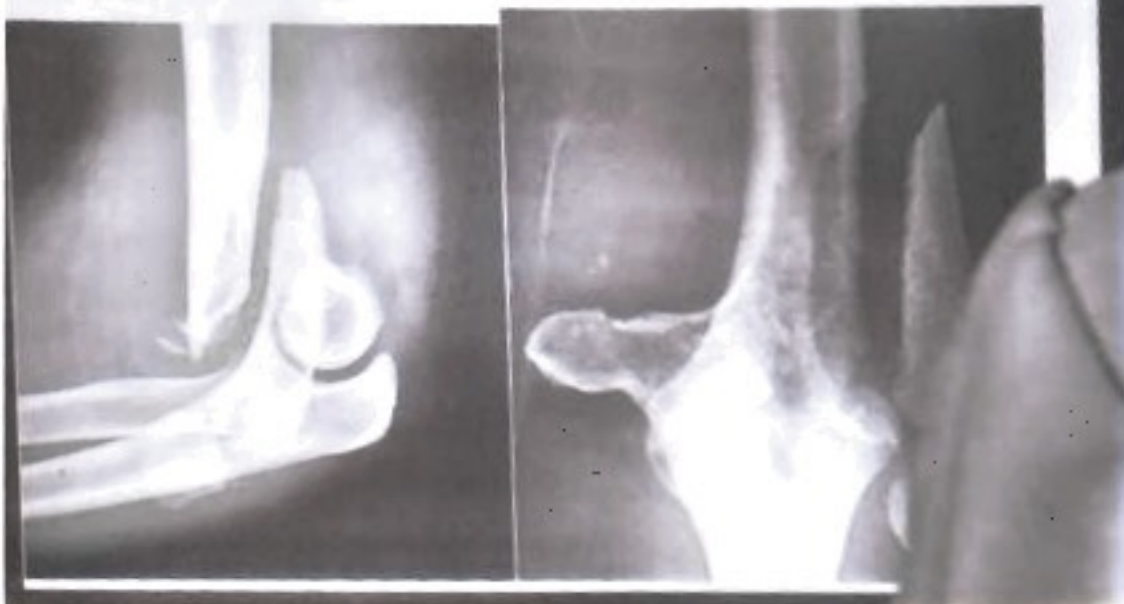

6-Diagnosis?



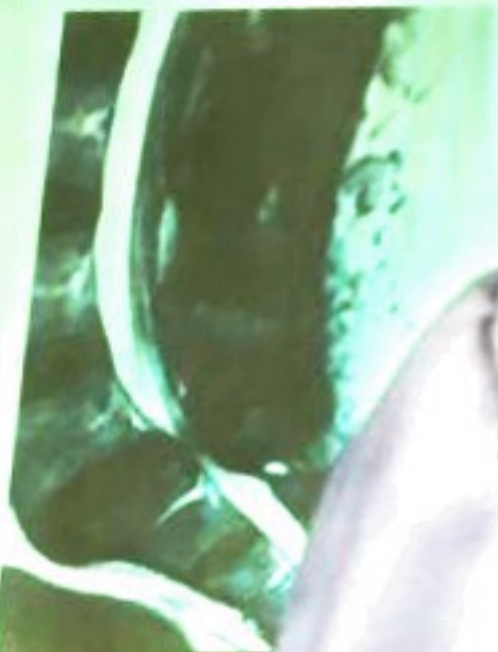

7-Diagnosis



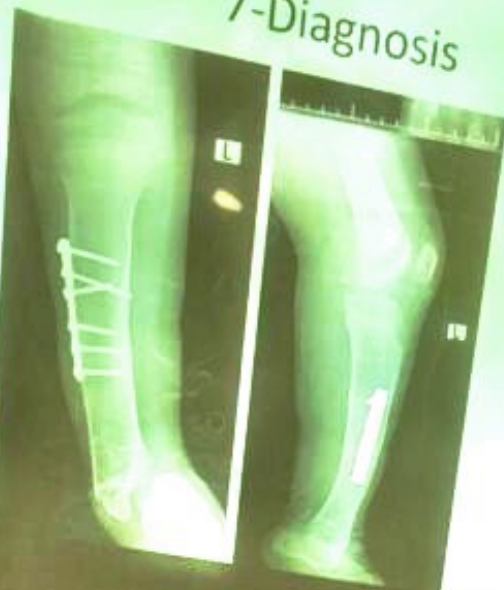

8-Classify



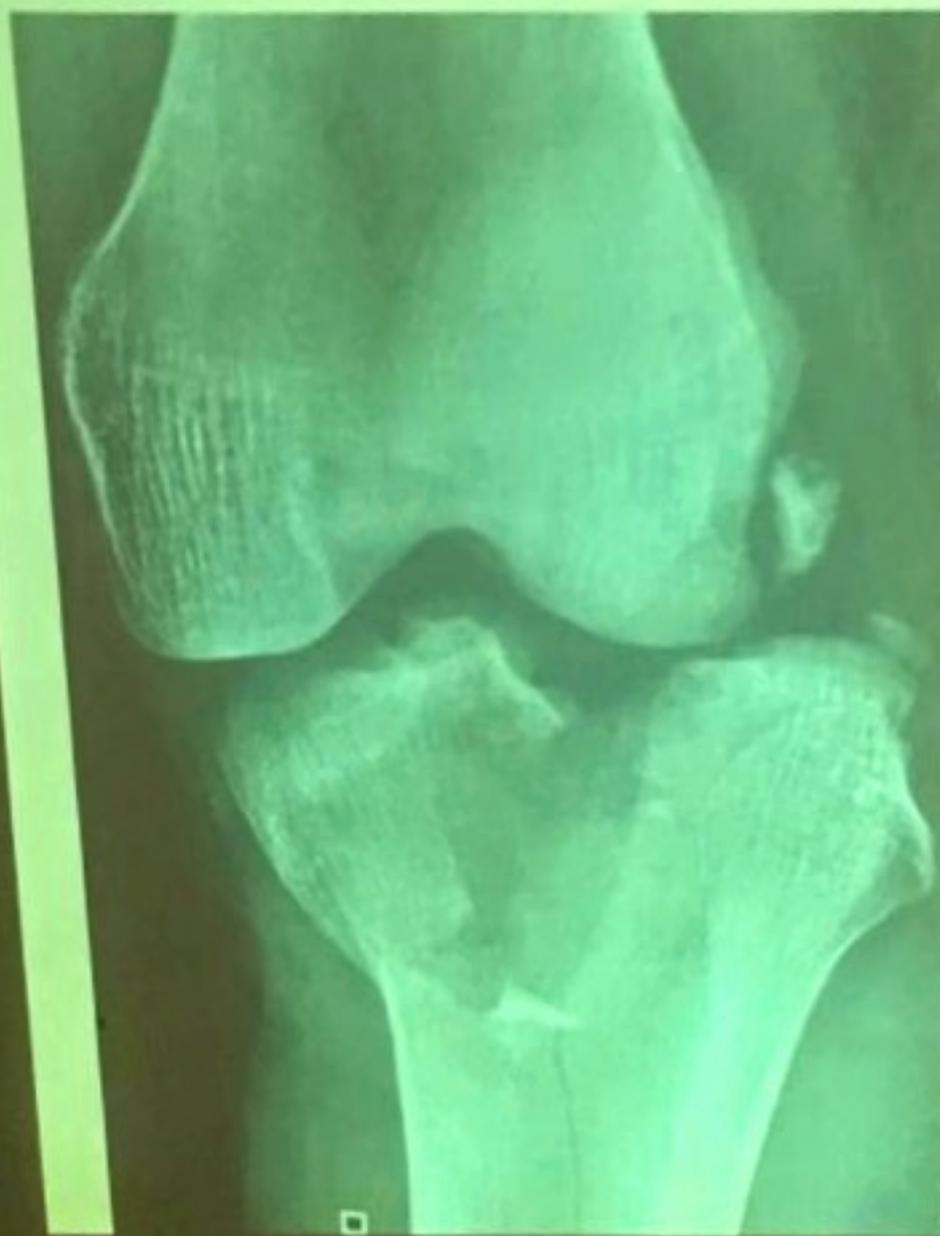

9-Diagnosis?



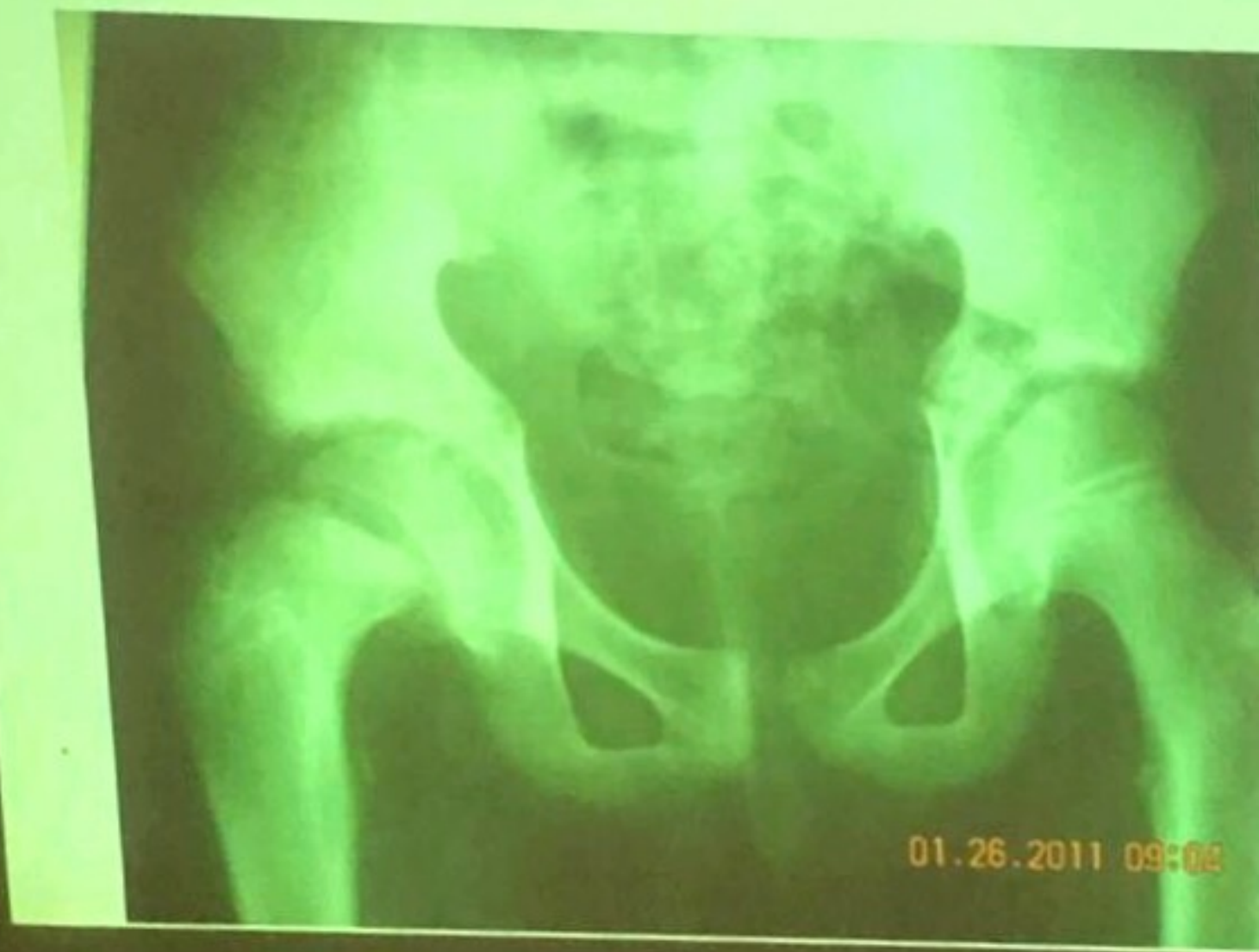

10-What kind of plating tech



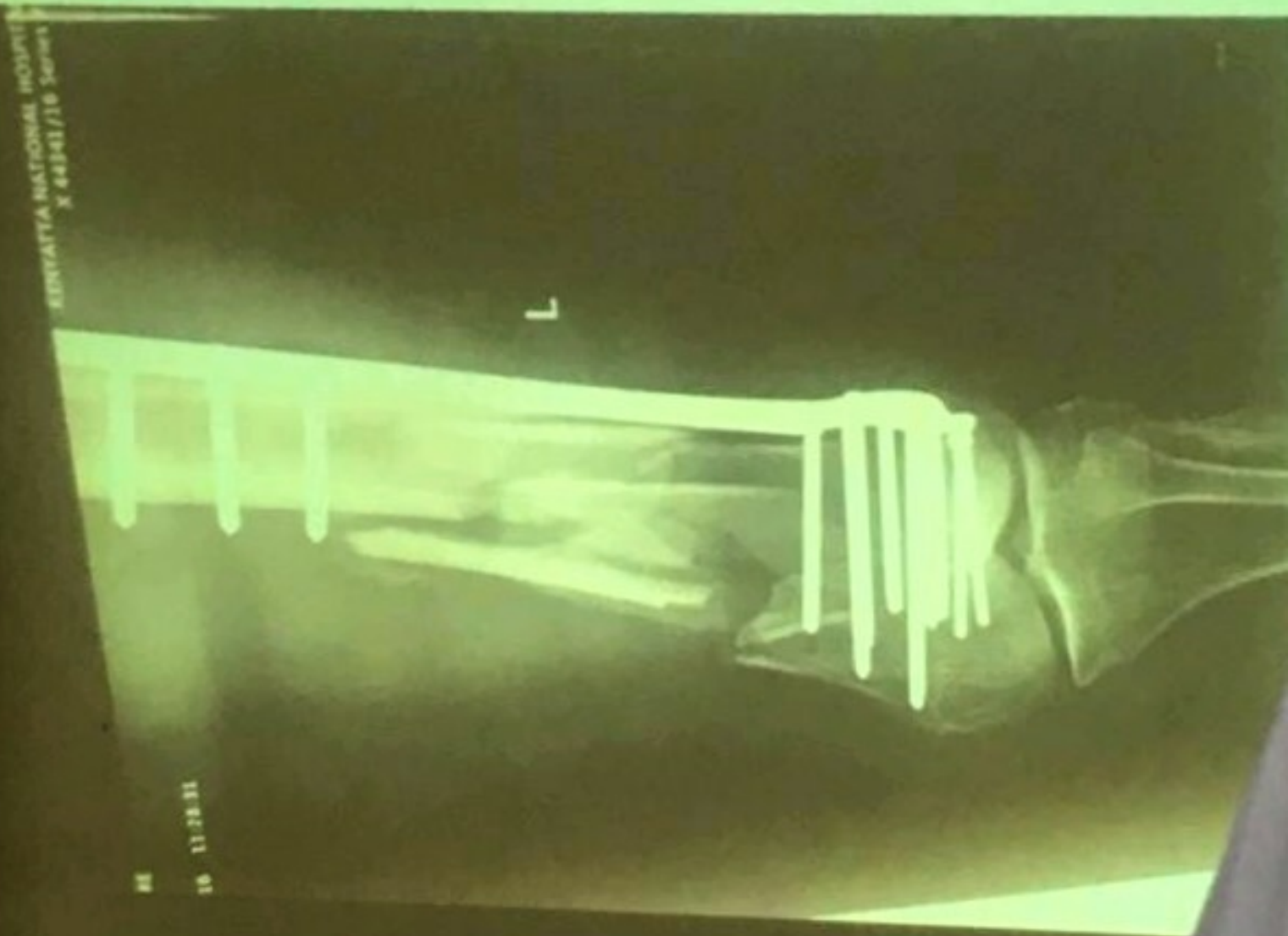

11-Diagnosis?



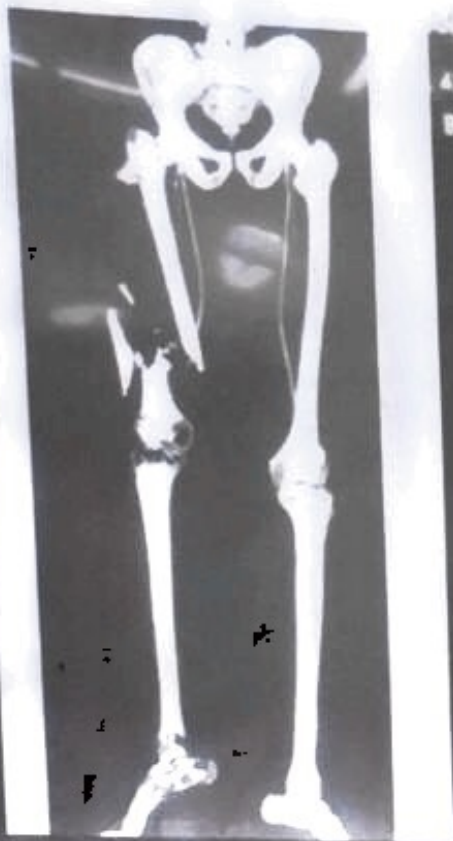

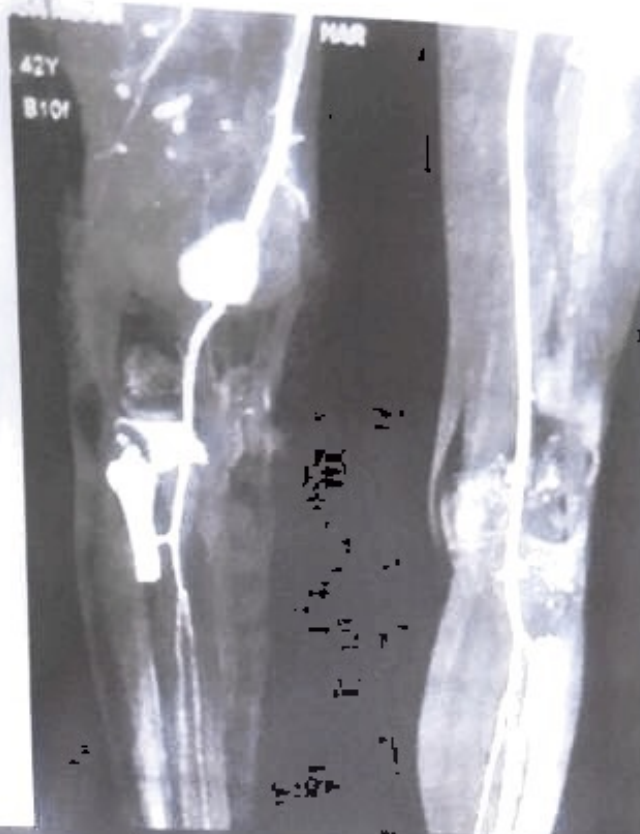

12-Diagnosis?



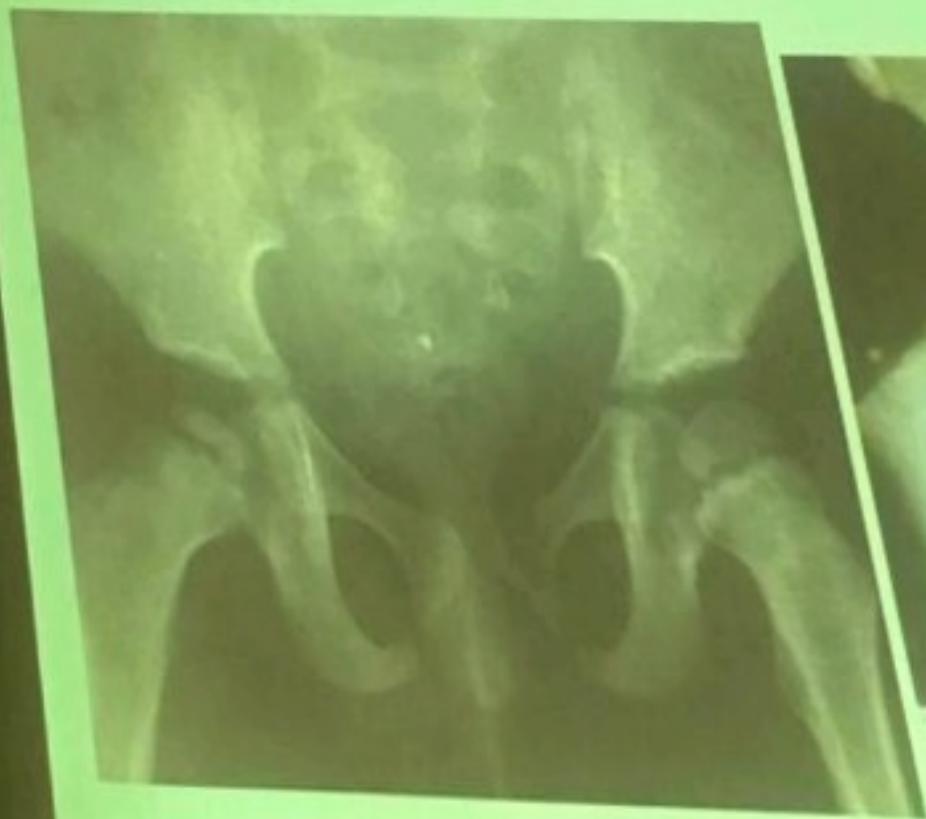

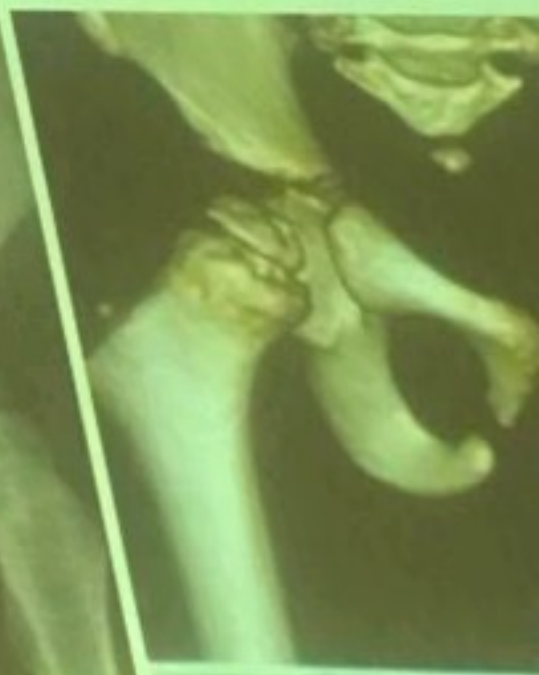

15-Diagnosis?



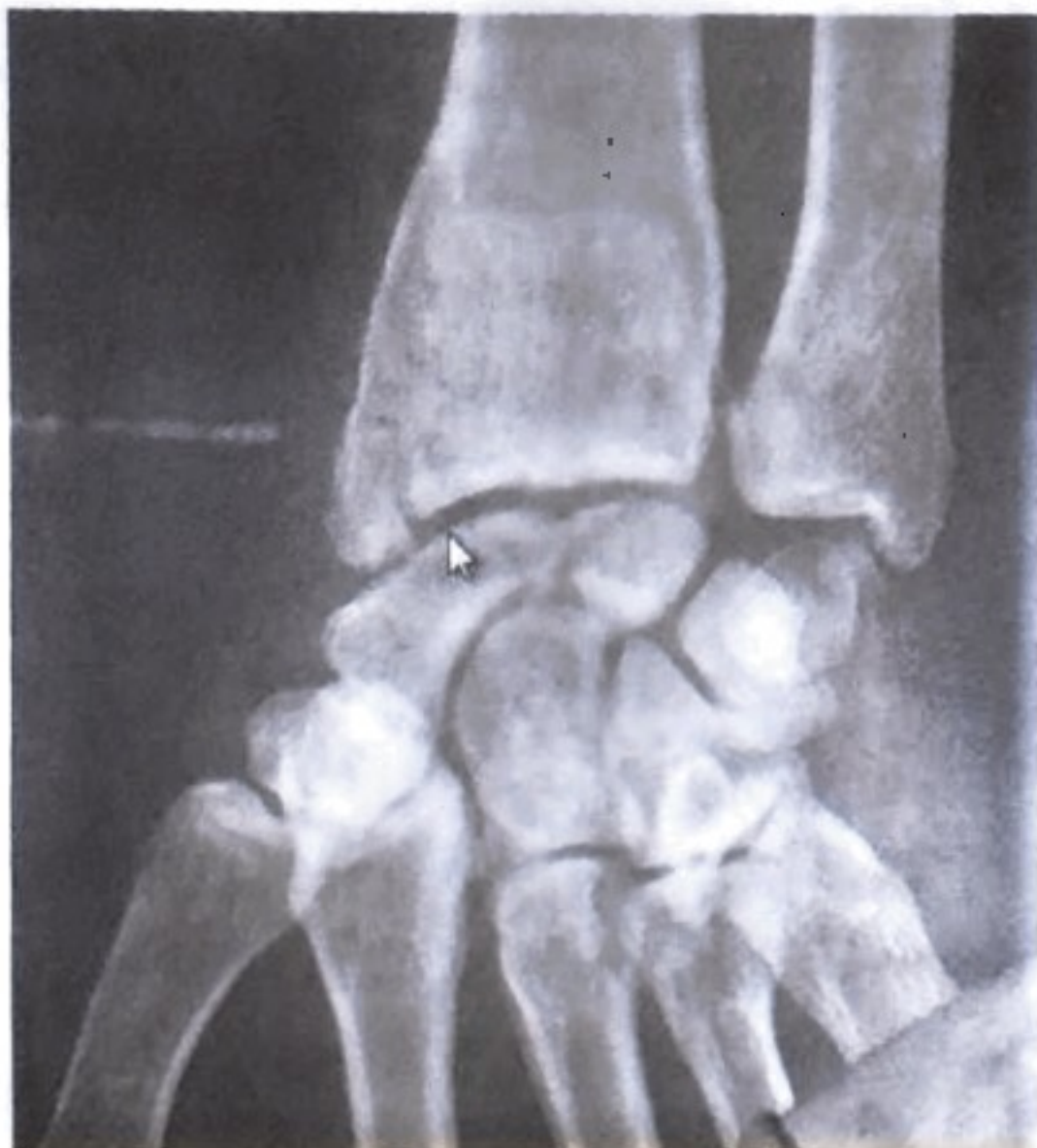

18-Identify the implan



20-Diagnosis?



21-The function of the screw circled blue?



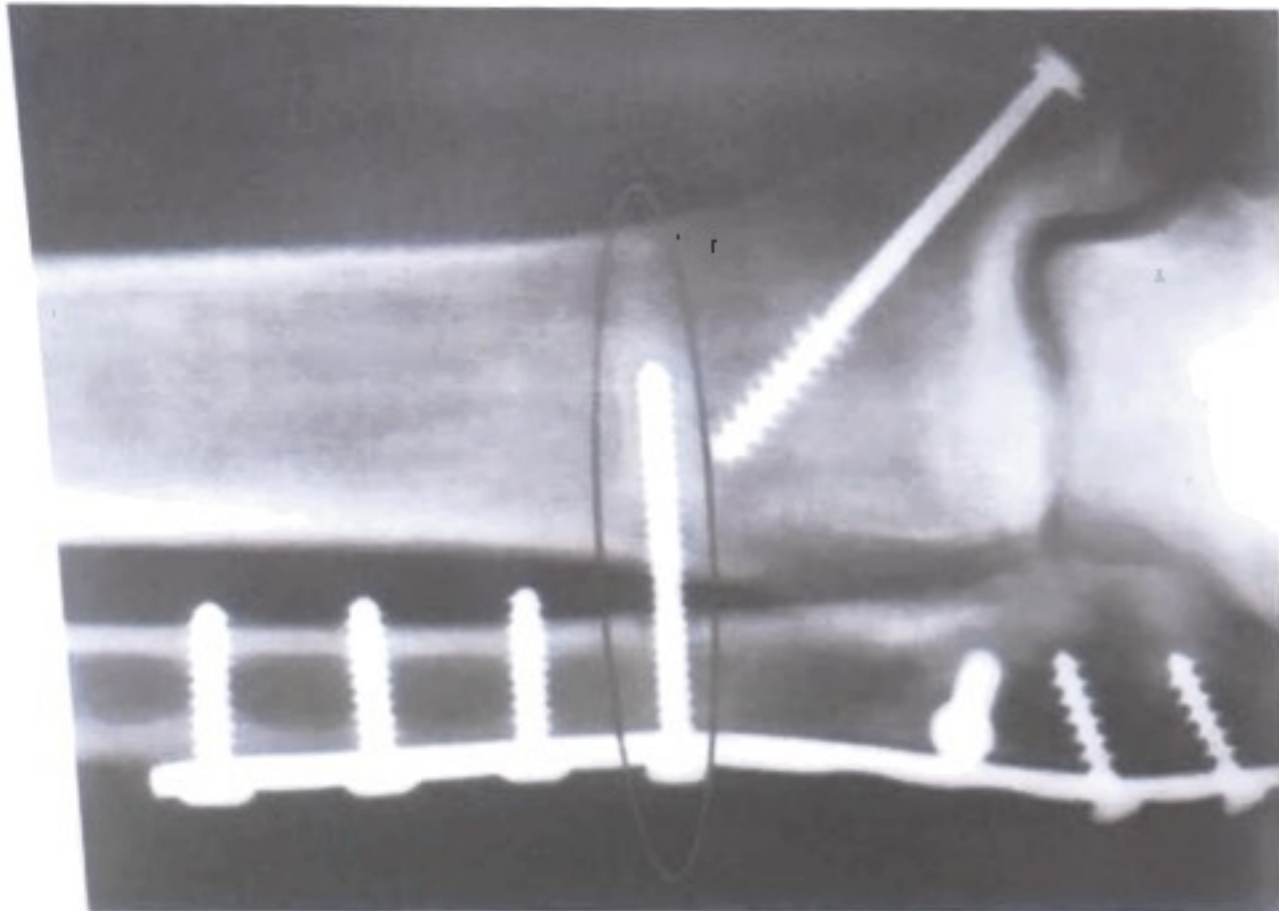

22-Name the line show



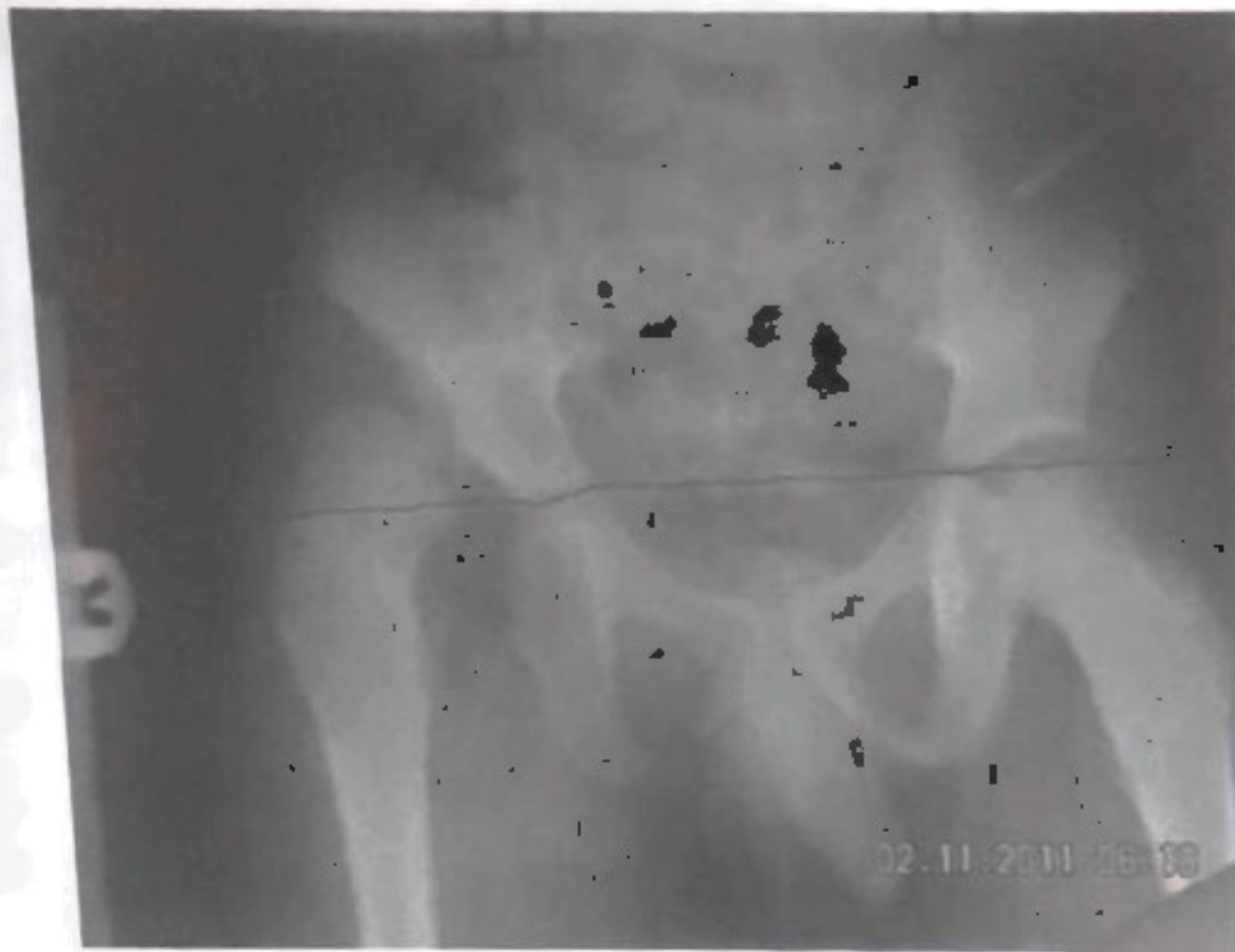

23. Diagnosis?



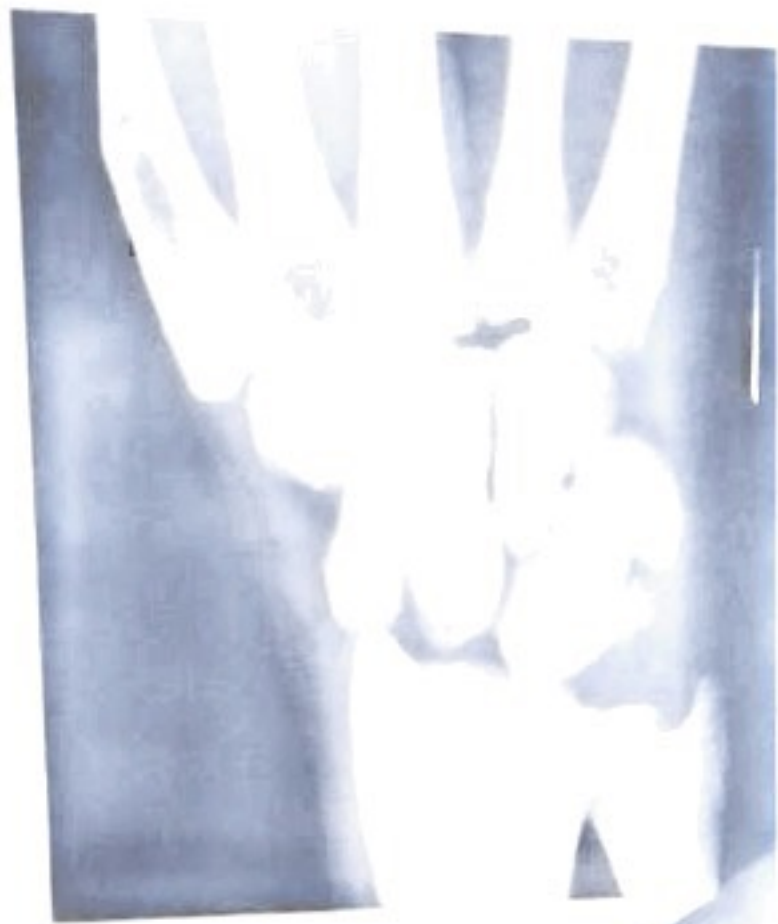

23. Diagnosis?



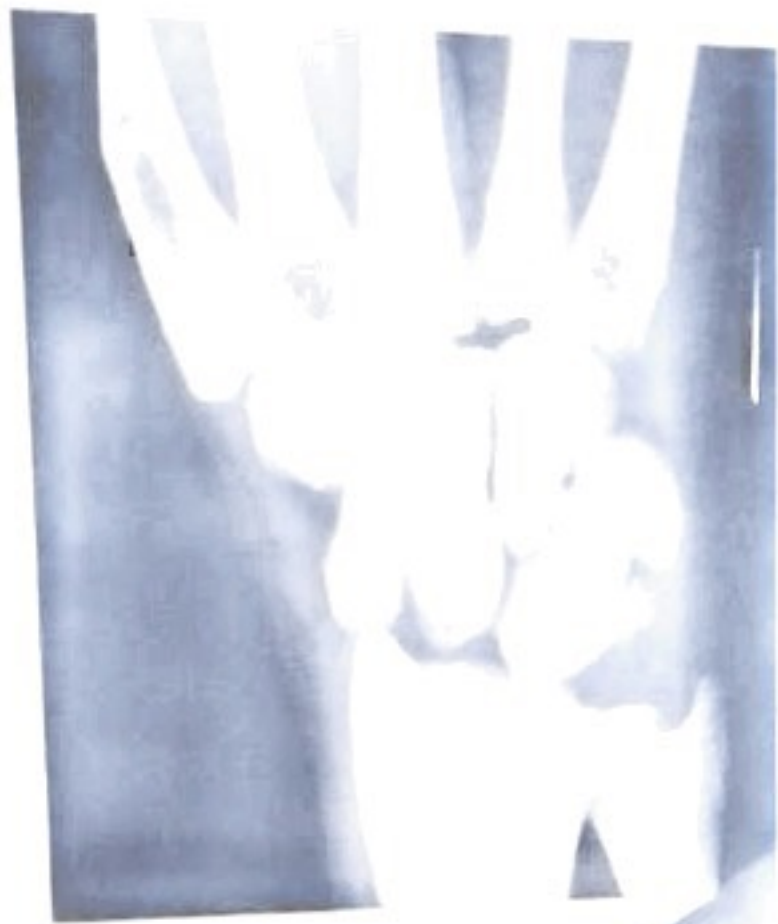

24-Diagnosis?



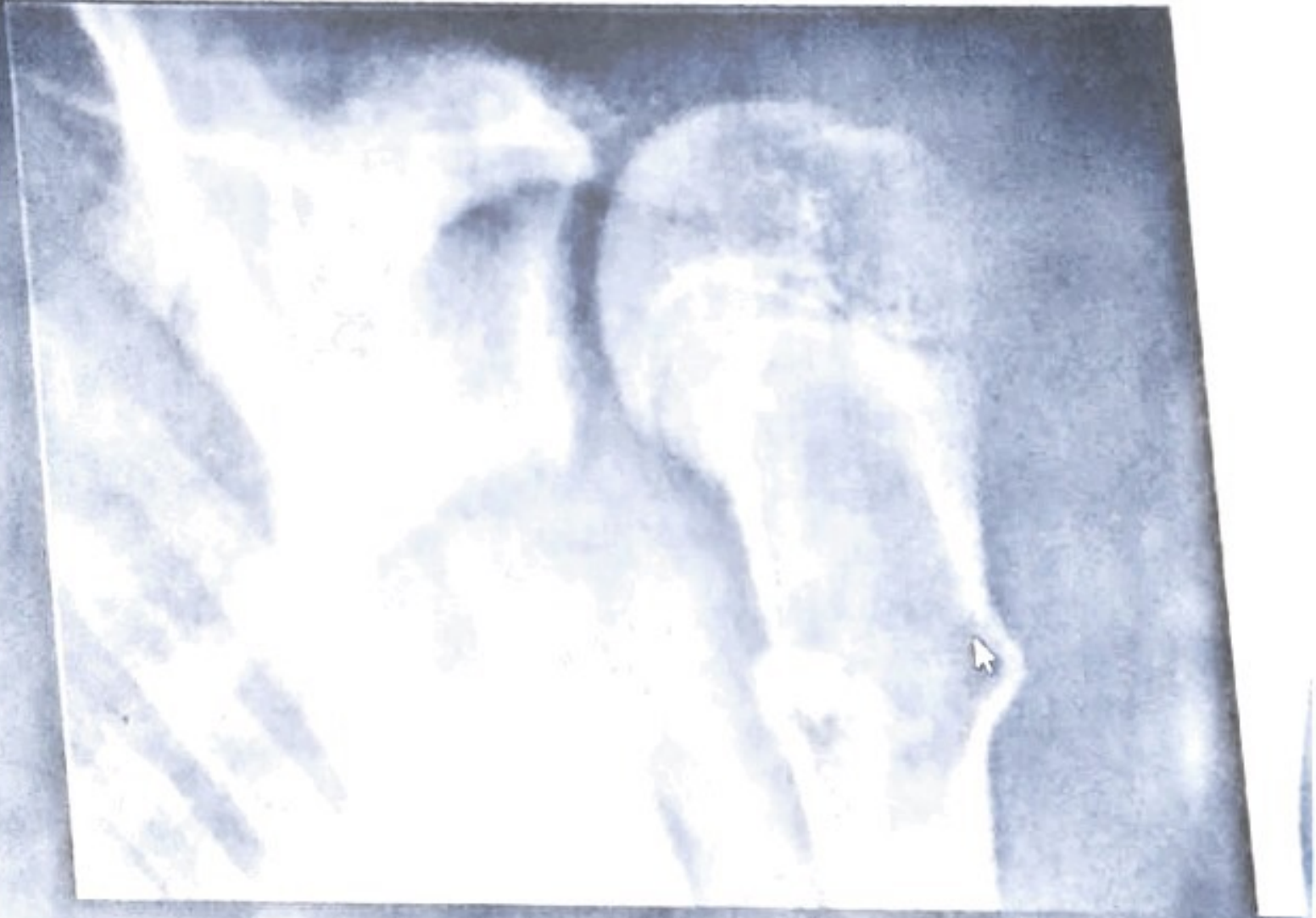

27-Name the technique shown?



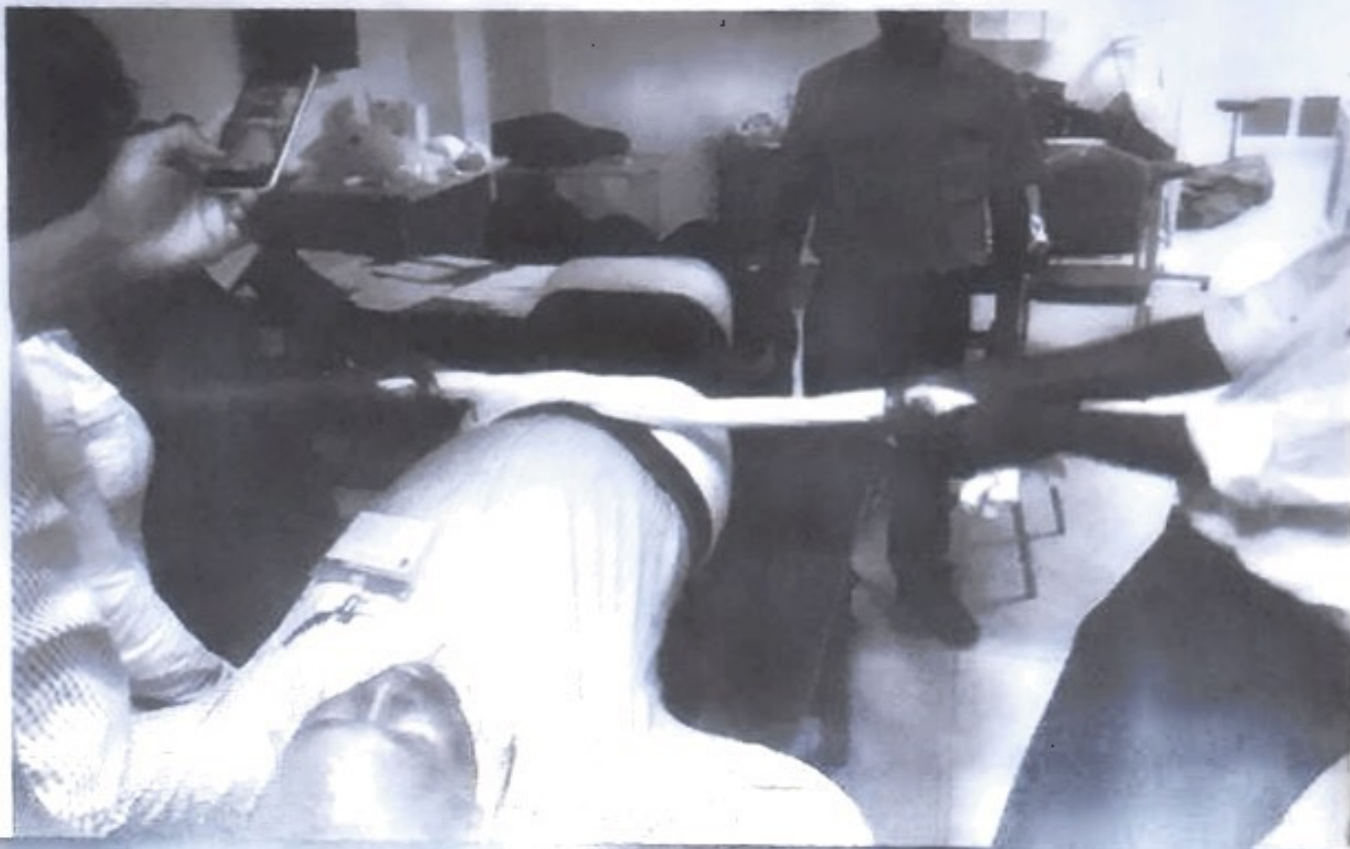

30-Diagnosis?



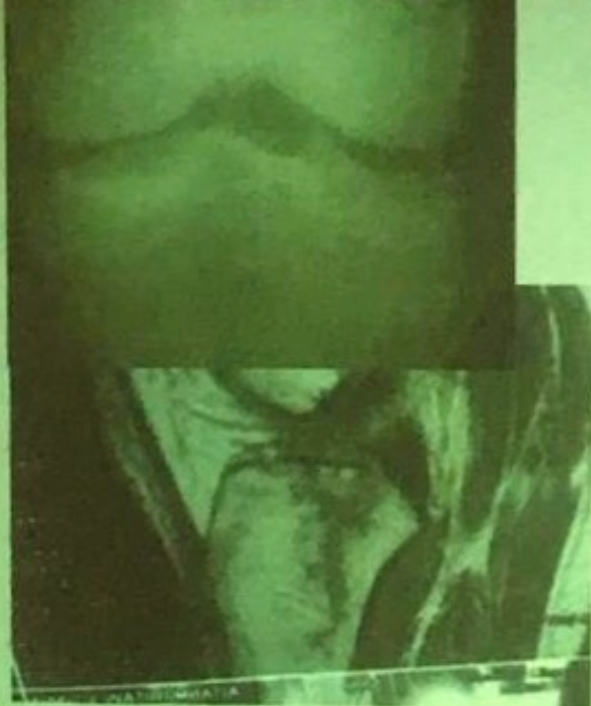

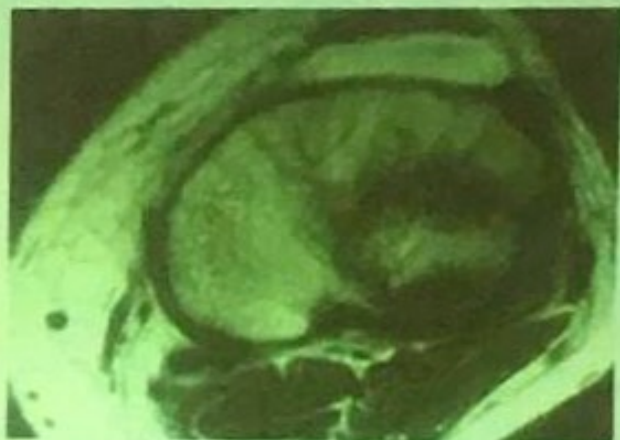

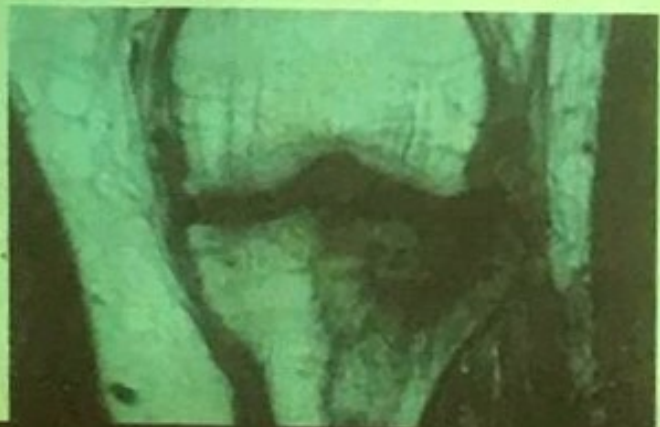

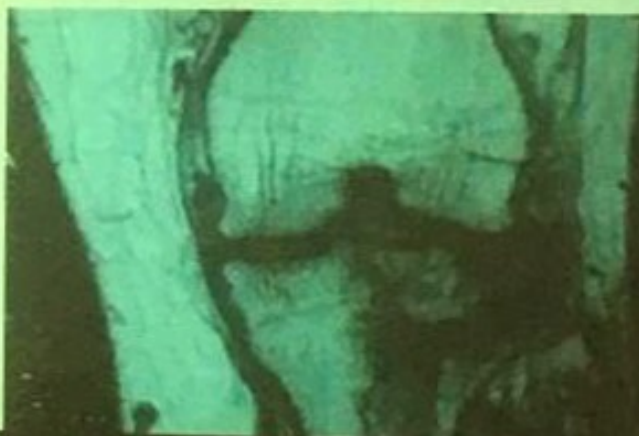

31-Diagnosis?



32. Diagnosis? Treatment?



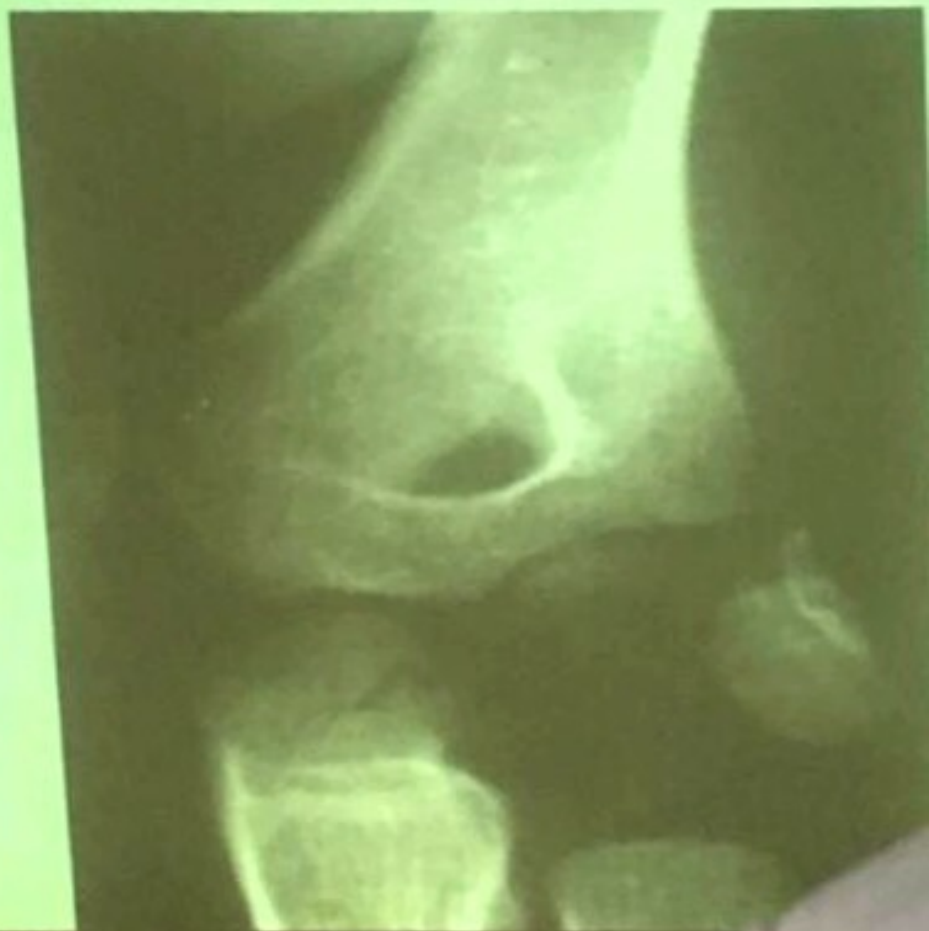

33-Diagnosis?



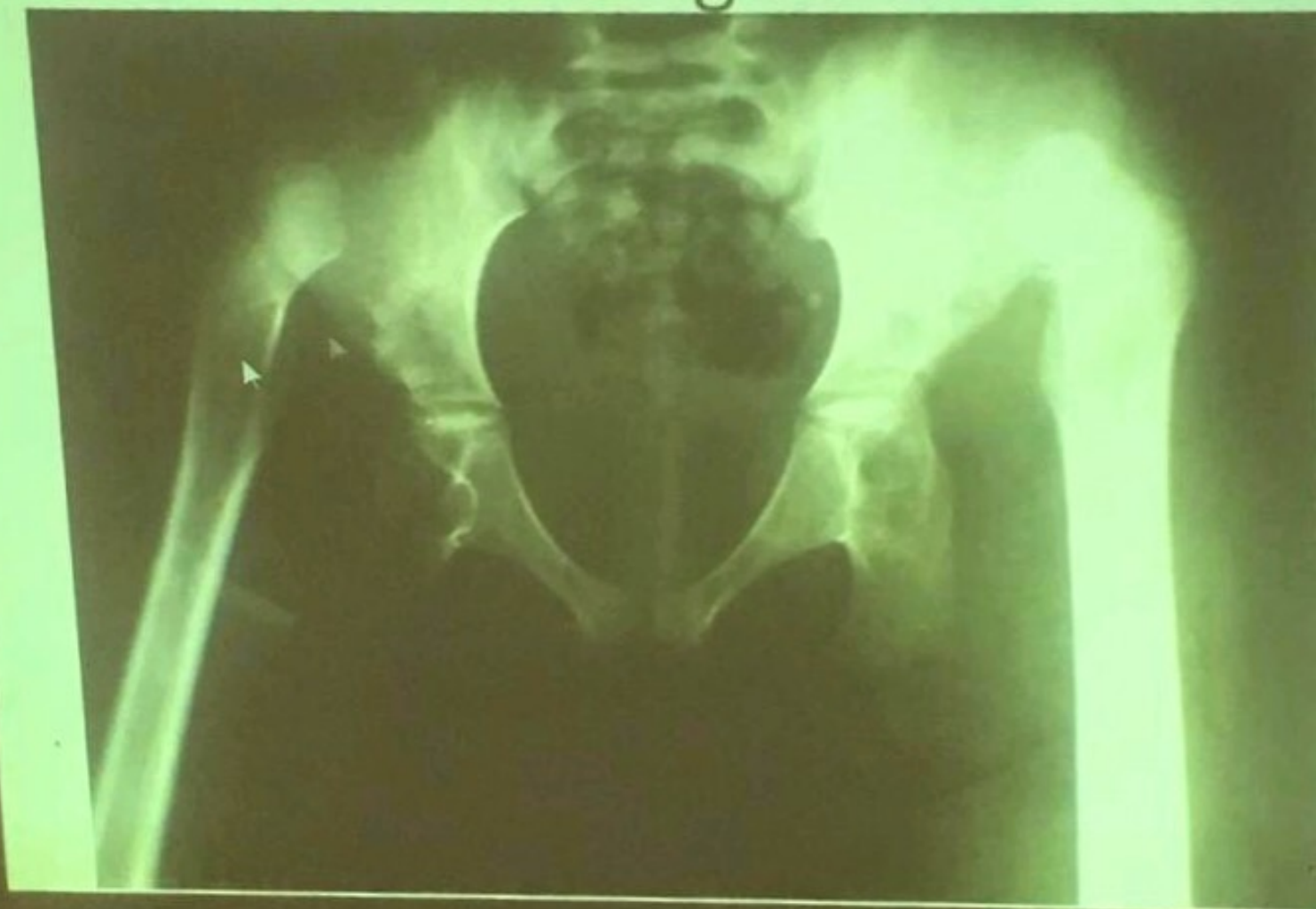

33-Diagnosis?



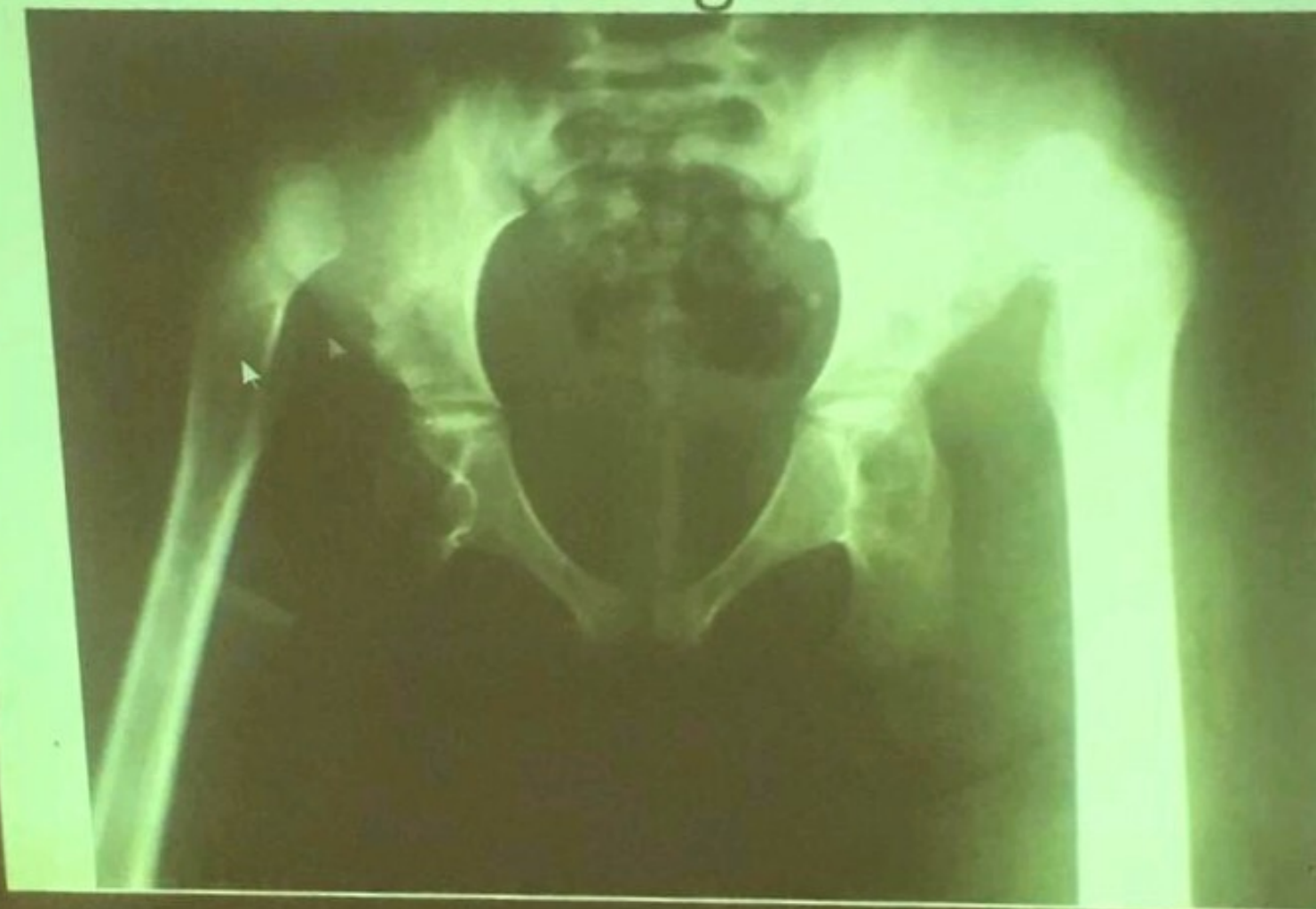

34-Patient with COM. What is in the red and blue rings?



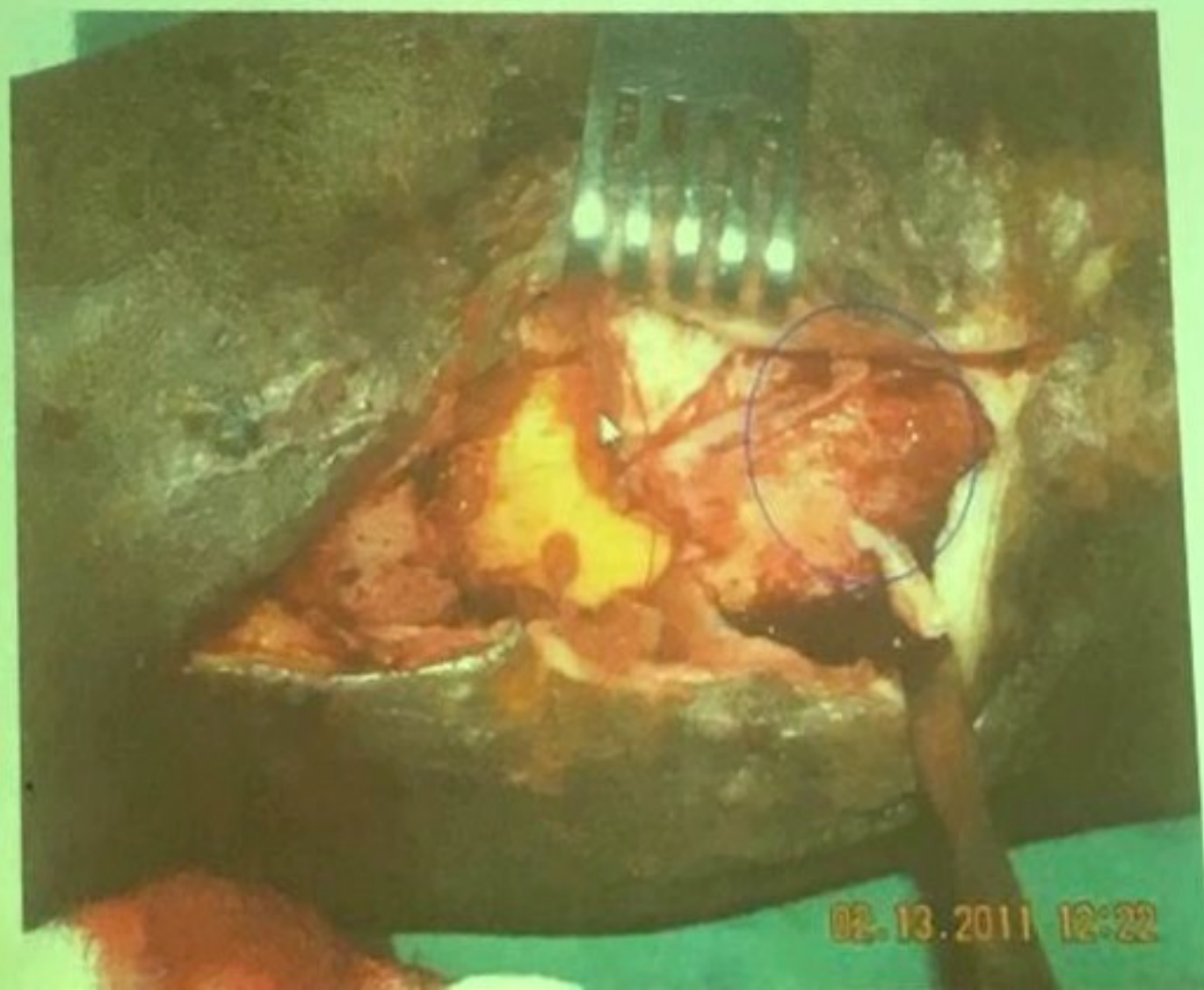

35-DIAGNOSIS?



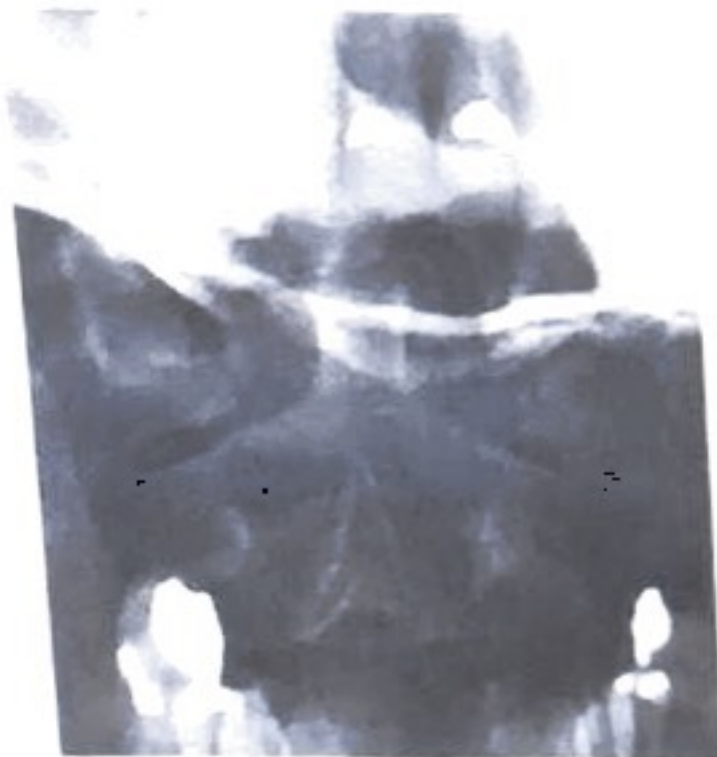

36. Diagnosis ? Which Sig



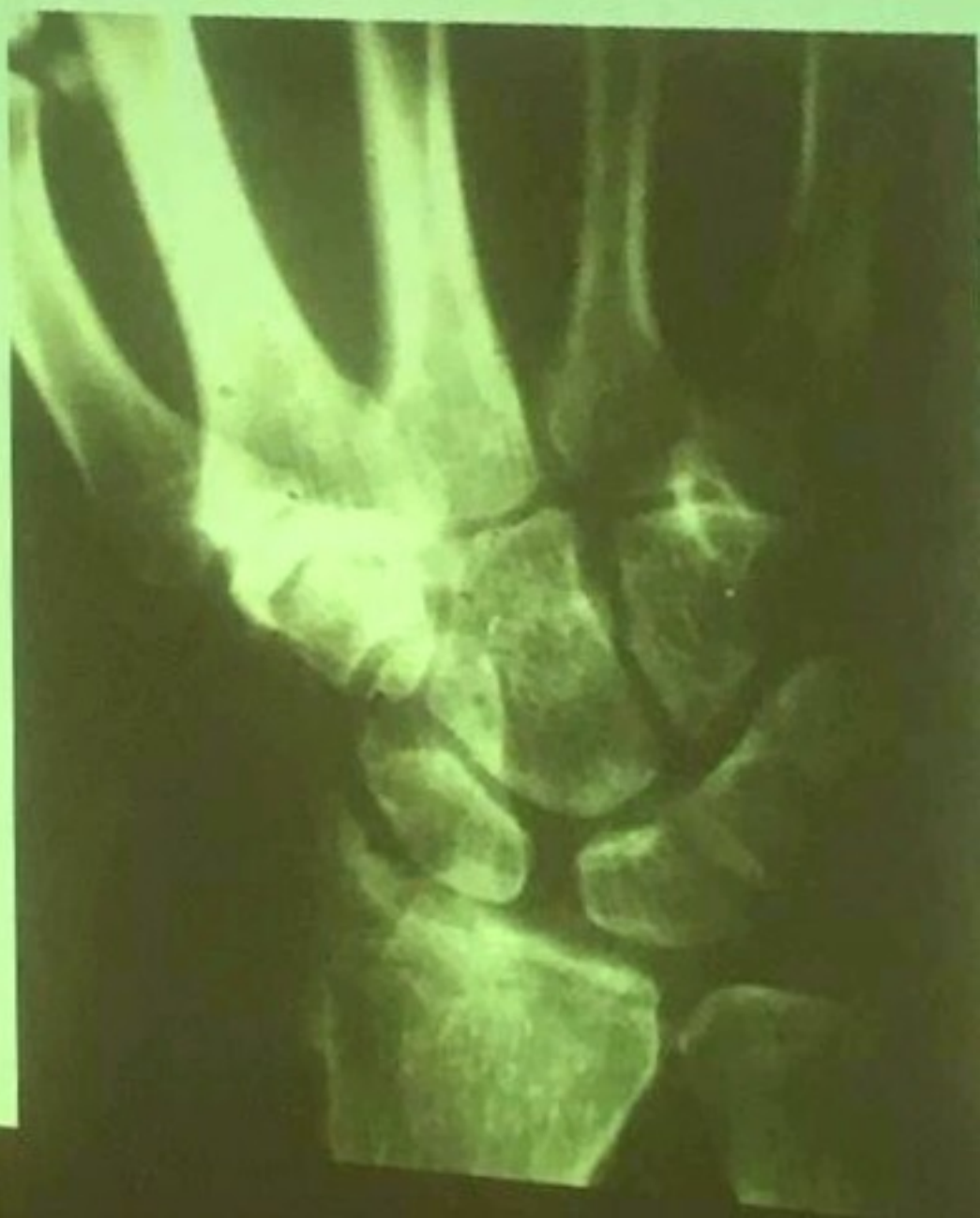

37. CTEV. If this child presents at 12yrs what treatment will be given?



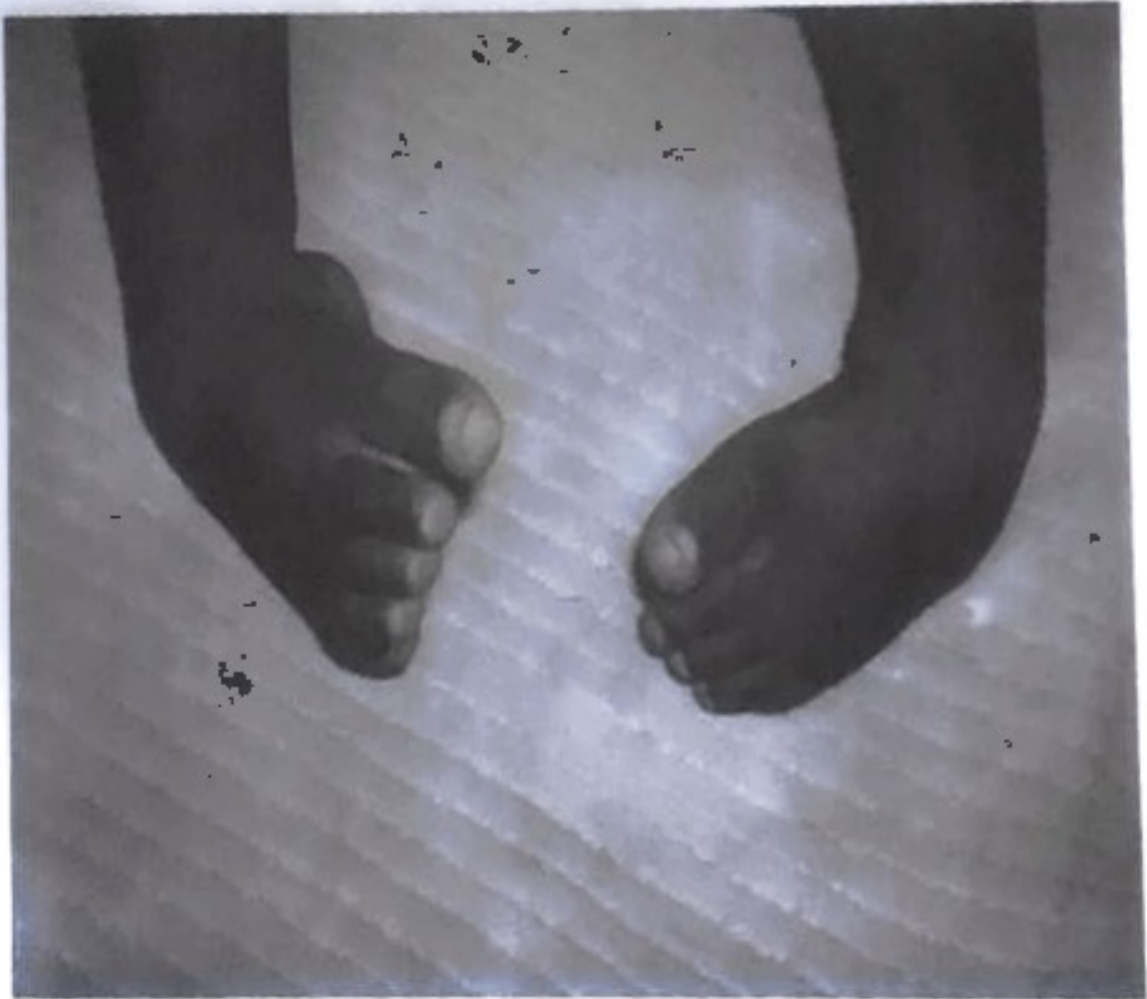

38- Classify the inj



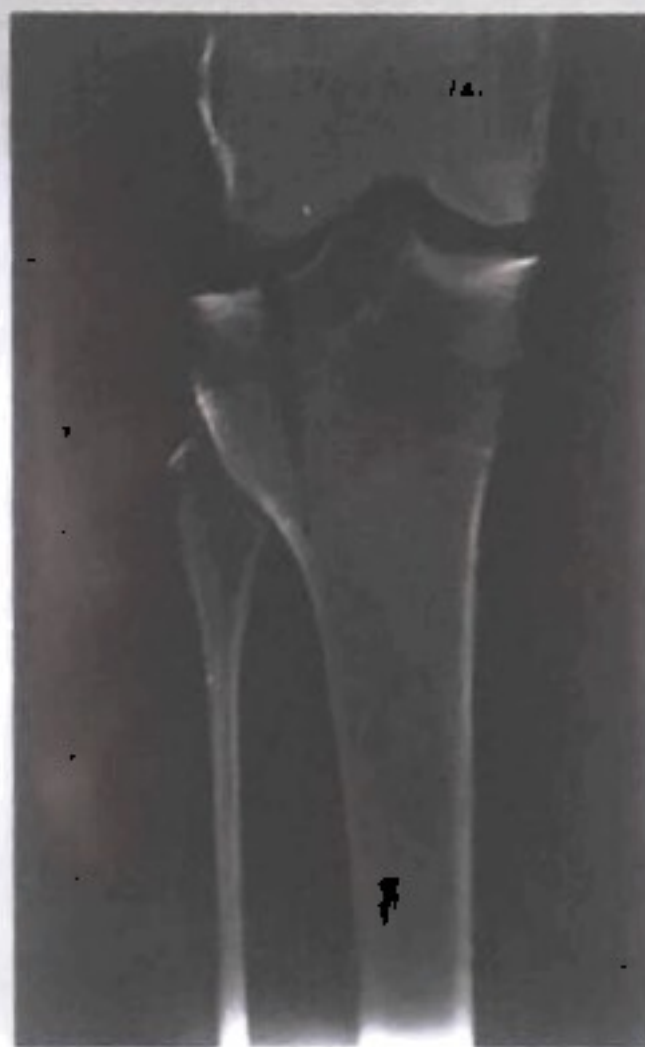

39. Diagnosis?



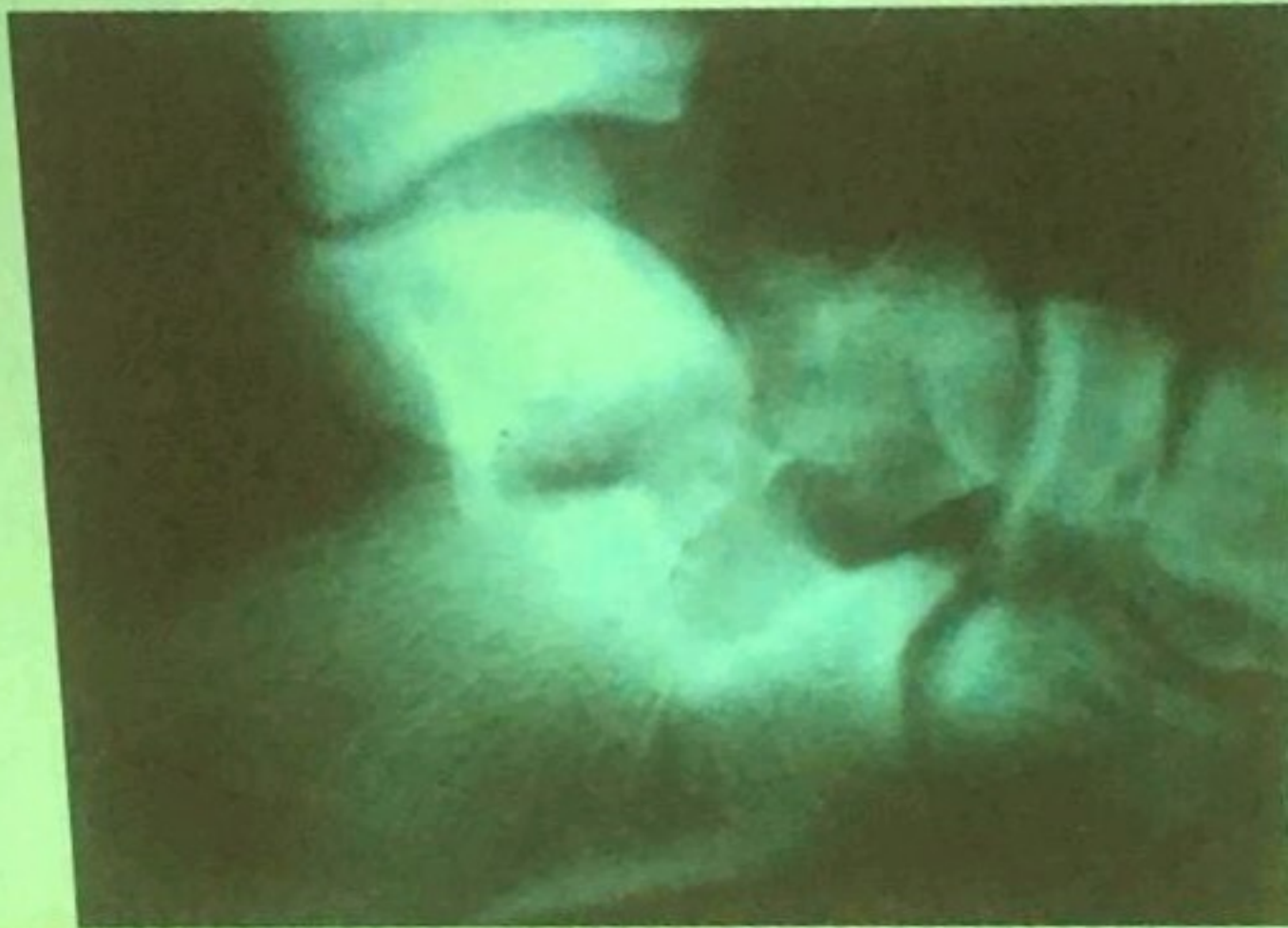

40-Diagnosis?

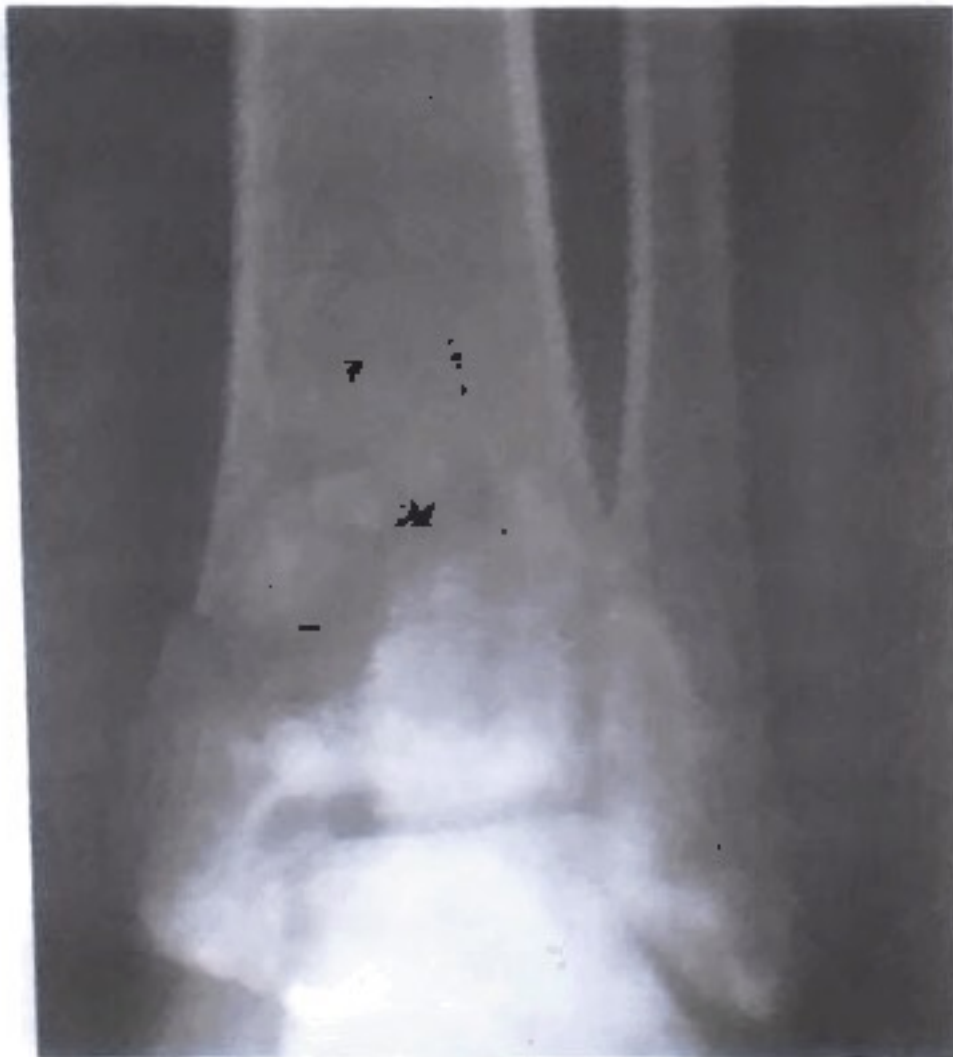

42-Diagnosis?



05.19.2011 11:57

43-Diagnosis?



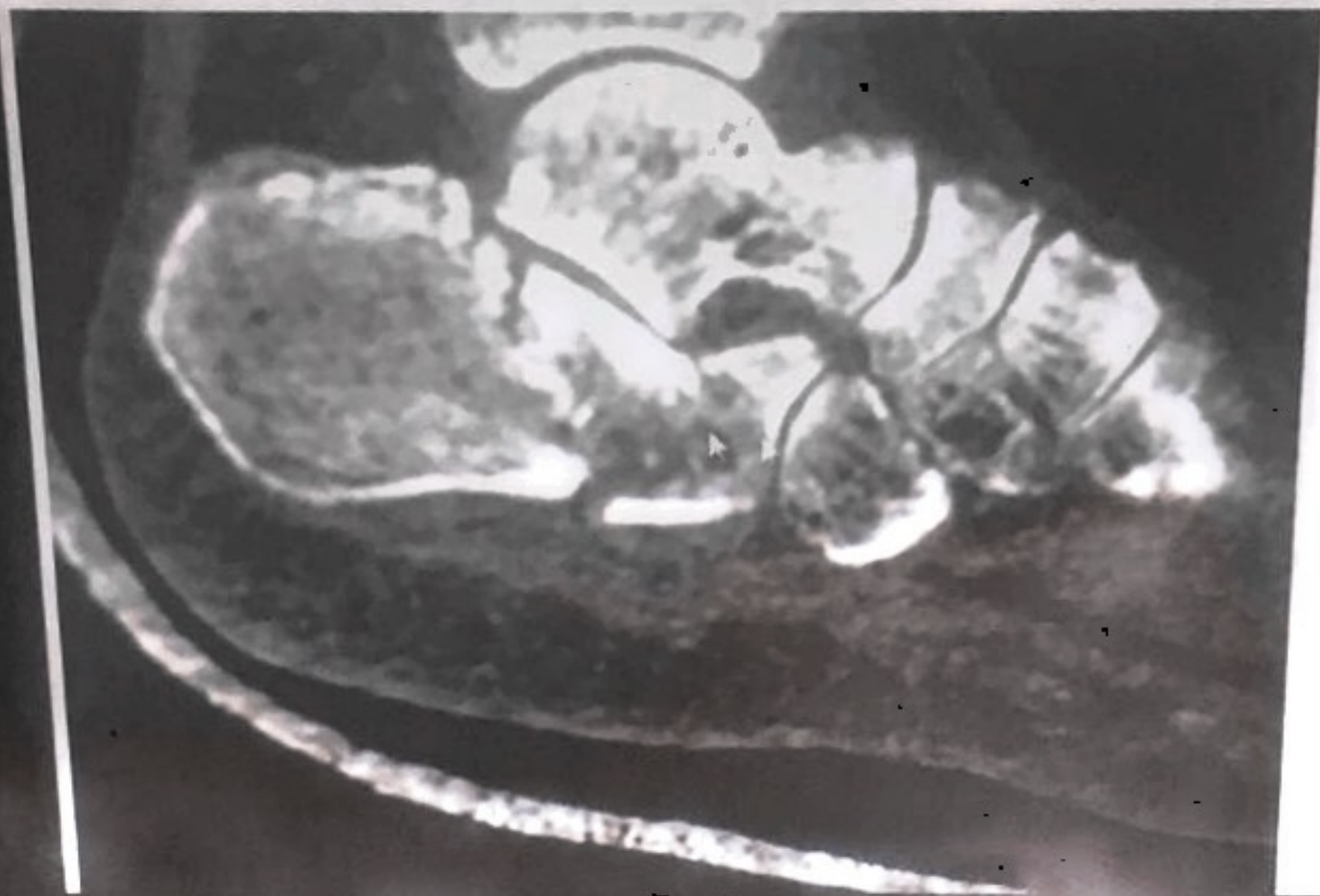

44-Diagnosis?



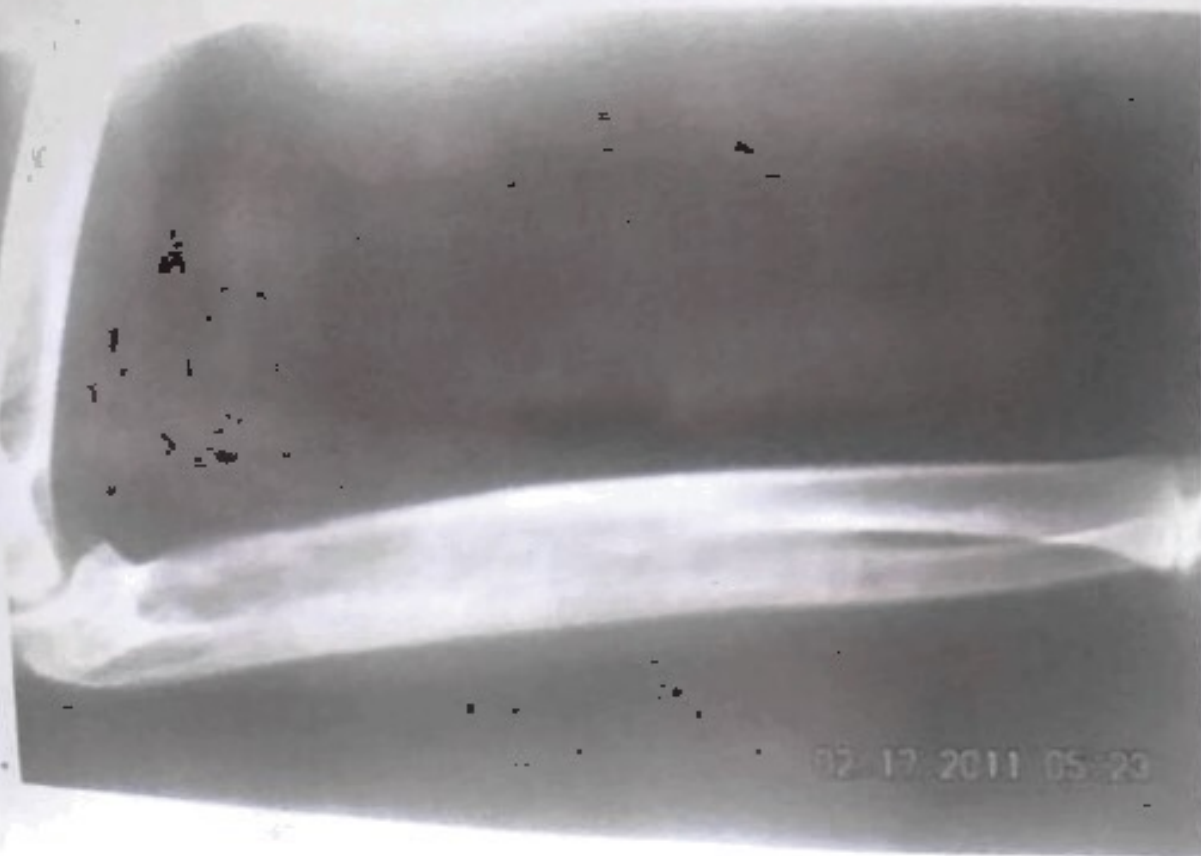

45-Diagnosis?



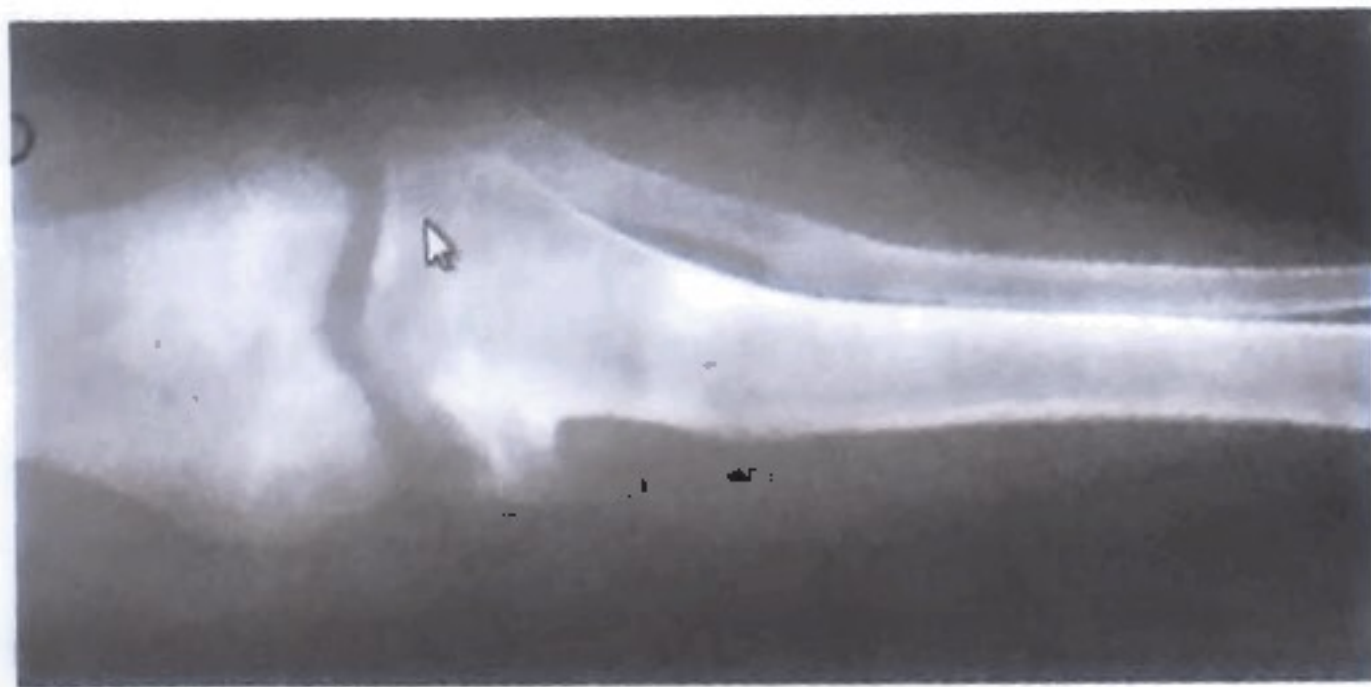

47-Classify the injury?



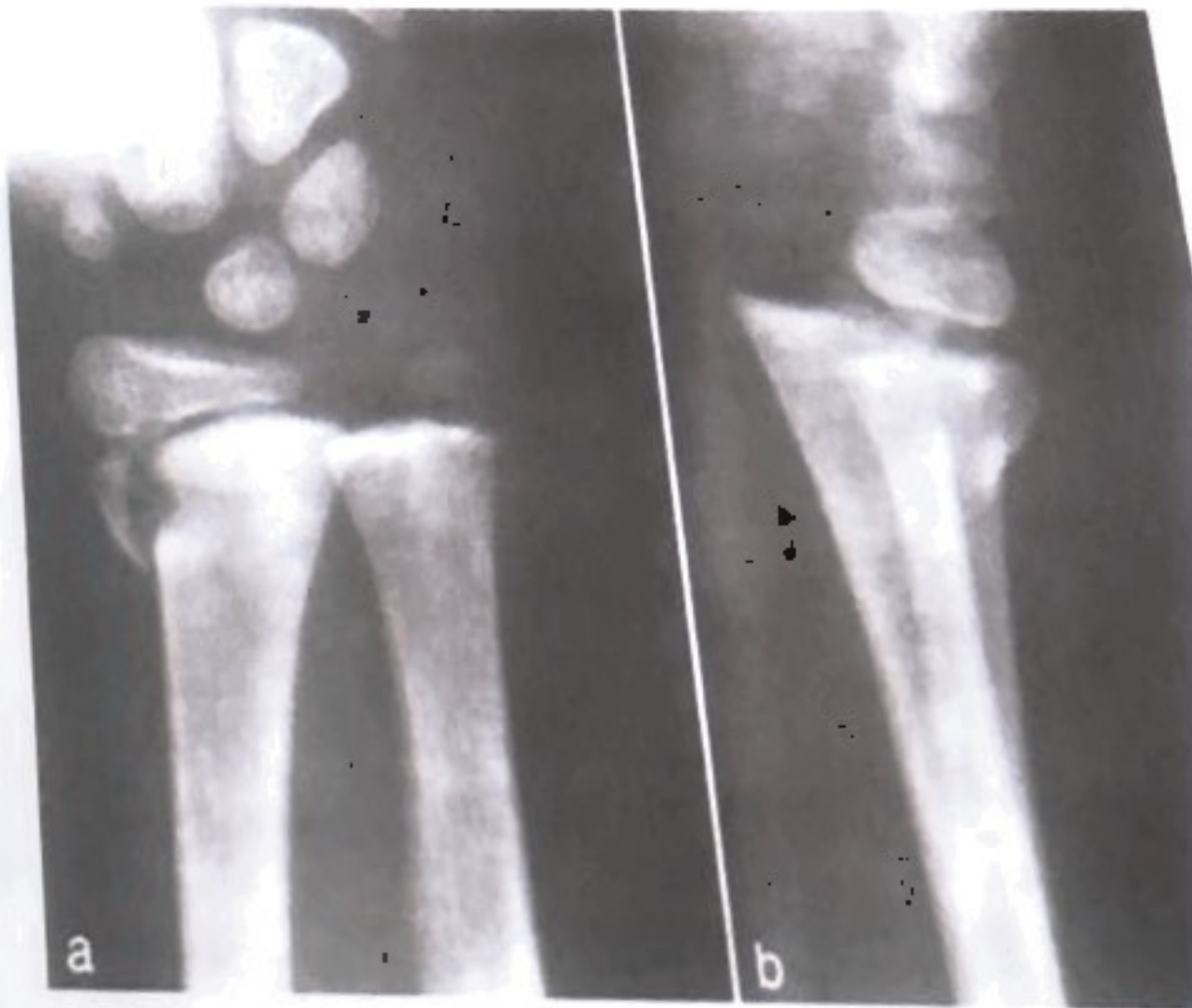

47-Classify the injury?



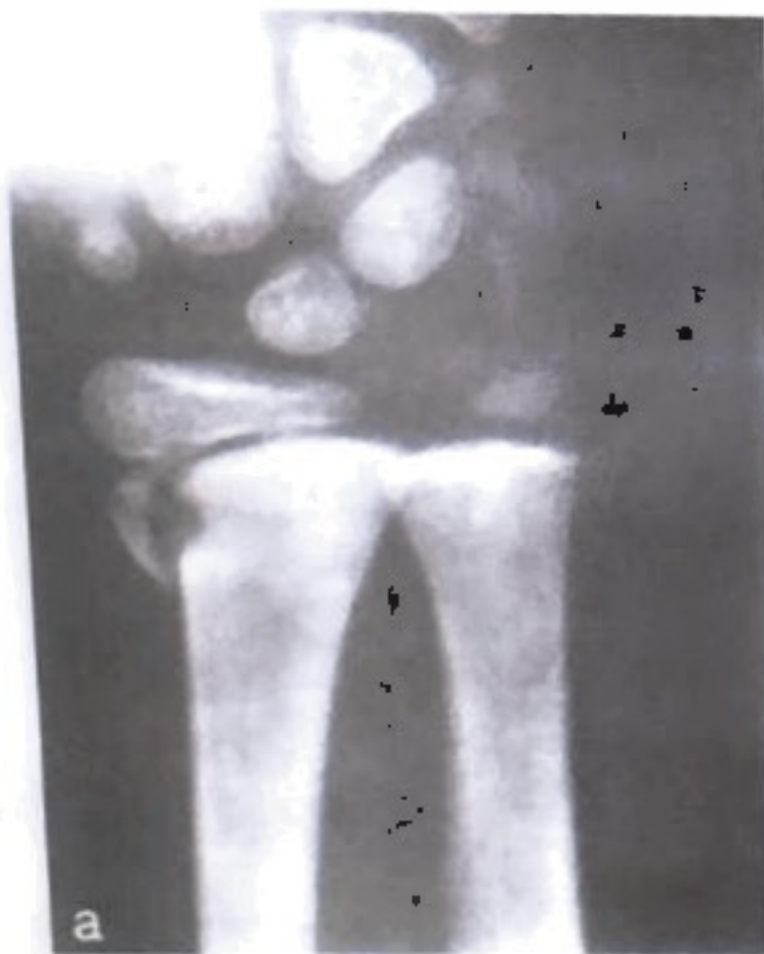

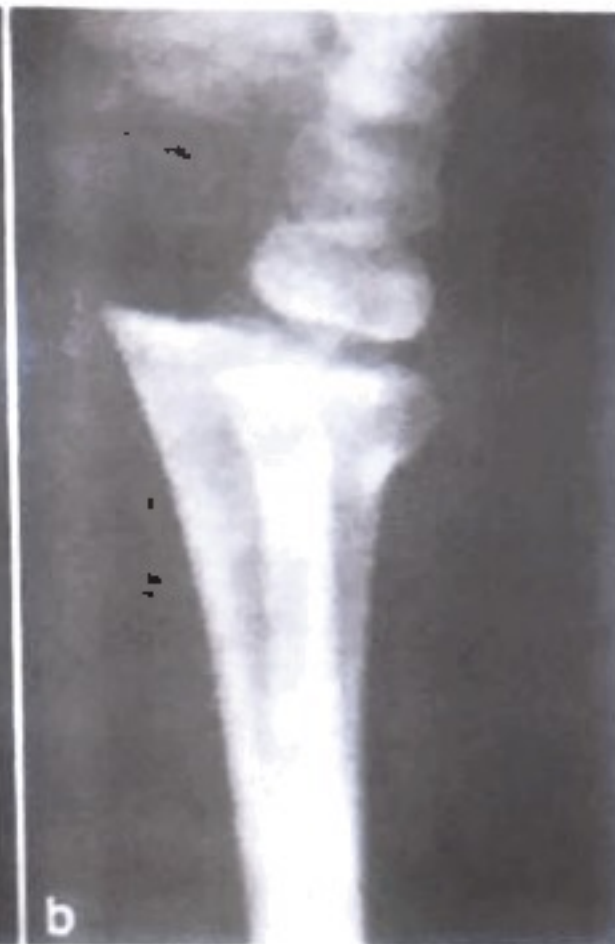

49-Diagnosis?

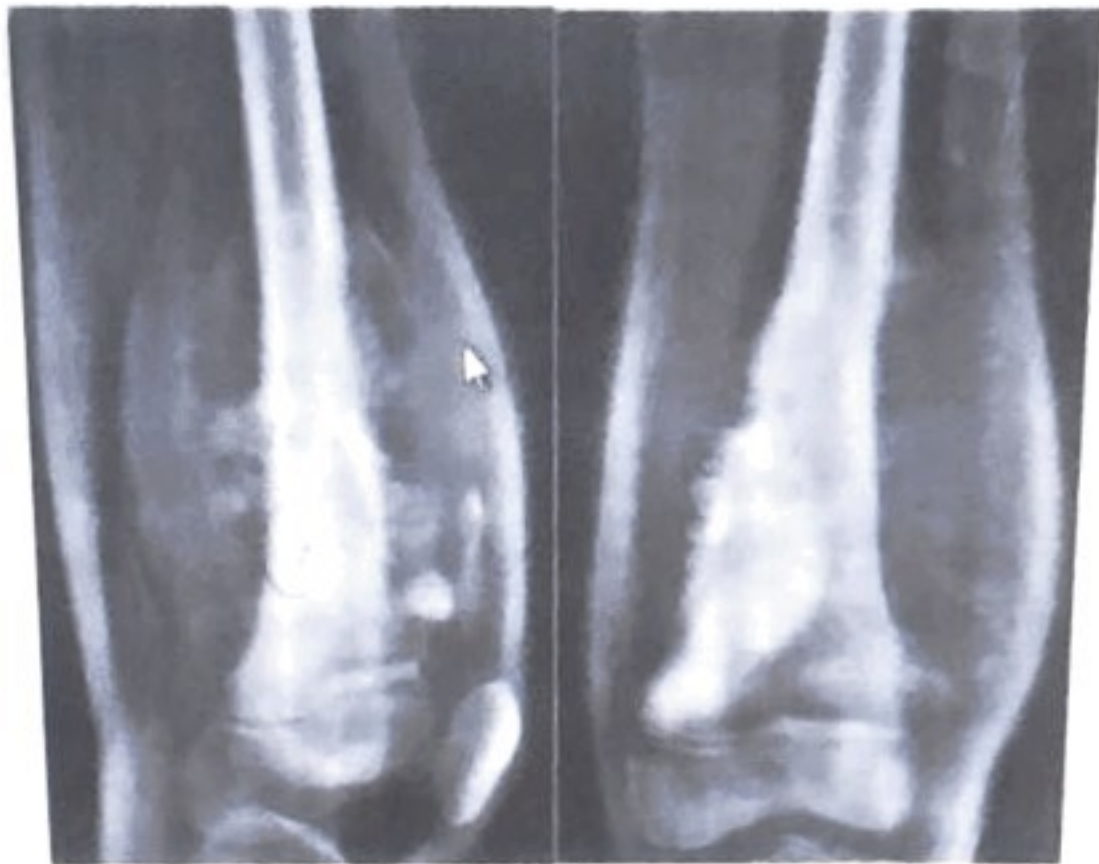

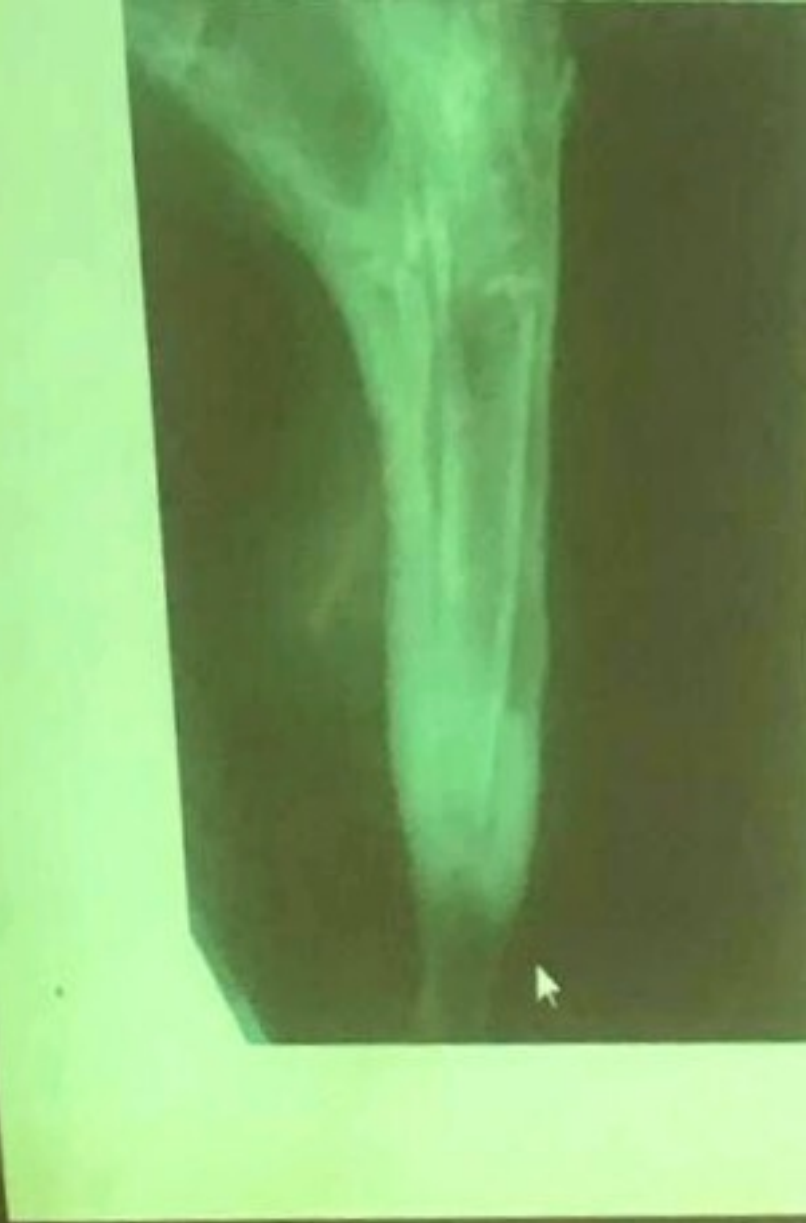

gnosis?

08.21.2012 10:26

48-CT-scan tibia. Describe the lesion?





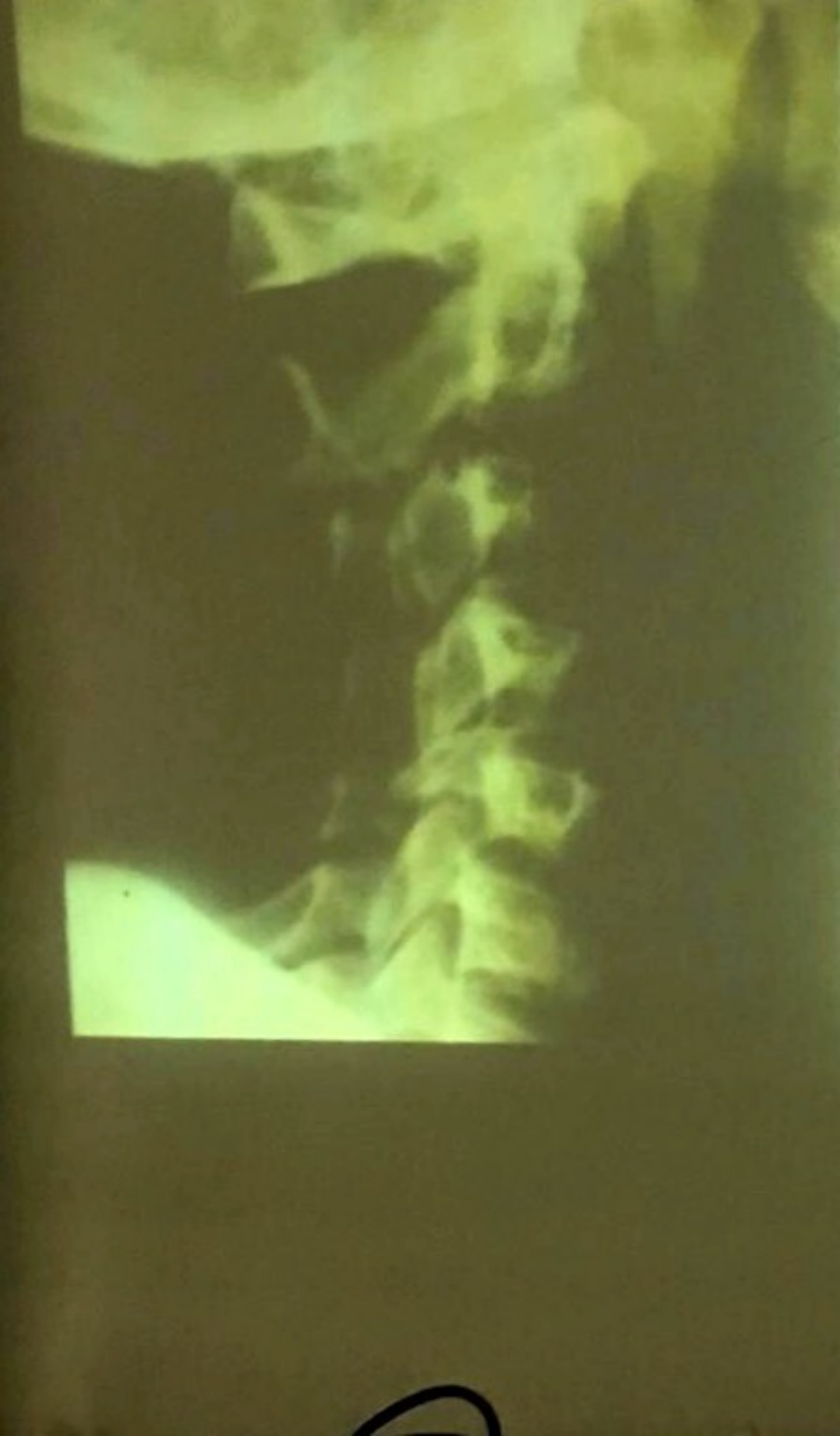

1. Interhumerous fracture femur: Congenital
2. Anteroposterior view? Open mouth
3. Garden class III
4. Open reduction and casting ✓
5. Hip dislocation (posterior) *
6. *
7. Displaced pillar ~~III~~ Fibula hemipneumothorax
8. Class II IV
9. Open Book Fracture Pelvis. SUP 2
10. Dynamic Compression Screw plate & screw. Bridge plating technique.
11. Distal Comminuted fracture ^{right} femur *
12. Bilateral acetabular fracture. Partes de
13. Osteopenic non-union ✓
14. Impacted
15. Fracture distal. radial styloid
16. Scapula. Bone ✓
17. Open reduction. Osteopetrosis
18. Non Screw & Nail. 90° Angle blade plate. Flange
19. arm sling ✓
20. exostosis ✓
21. Maintain syndesmosis ✓ syndesmosis screw.
22. Helgelheimer's line ✓
23. Fibular head dislocation.
24. Osteosynthesis. ^{fixation}
25. Osteomyelitis ✓
26. flexion & supination ^{posterior}
Dislocation →
27. ^{penis} hip binding ✓
28. Hip reduction ✓
29. Shoulder dislocation ✓ Posterior (#)

31. Achondroplasia Proximal femoral focal defect
32. K-wires -fracture lateral condyle TF
33. DDH
34. Squamous (pale yellow) Involucrum (pale white)
35. # of c1 ^{Jackson} fracture (open mouth X ray)
36. Fracture Scapholunate ligament tear (Terry Thomas sign)
37. Surgical Connection ✓ Osteotomy, arthrodesis
38. *
39. Calcaneal spur x
40. Pilon fracture
41. Mosher layh identifying side → pathology^{x 1/2} ✓
42. Burns - Contractures Actrodactyls (absence of middle d. gc)
43. *
44. Ankylosis of radial ulnar joint radioulnar synostosis
45. Blount's dx - cause of genu varum (epiphysis poorly formed - breaking of metaphysis)
46. *
47. Weber & Spector Hares
48. Brodie's abscess Osteoid osteoma
49. Bone tumor ✓
50. ✓

1. Intertracheal fracture femur. Congenital
2. Anteroposterior view? Open mouth
3. Garden class III
4. Open reduction and casting ✓
5. Hip dislocation (posterior) *
6. *
7. Displaced pelvis ~~III~~ Fibula hemipneumothorax
8. Class II IV
9. Open Book Fracture Pelvis. SUP 2
10. Dynamic Compression. Locking plate & screws. Bridge plating technique.
11. Distal Comminuted fracture ^{right} femur *
12. Bilateral acetabular fracture. Partes de
13. Osteopenic non-union ✓
14. Impacted
15. Fracture distal. radial styloid
16. Scapula. Bone ✓
17. Open reduction. Osteopetrosis
18. Locking Screw & Nail. 90° Angle blade plate. Flange
19. arm sling ✓
20. exostosis ✓
21. Maintain syndesmosis ✓ syndesmosis screw.
22. Helgelheimer's line ✓
23. Fibular head dislocation.
24. Osteosynthesis. ^{fixation}
25. Osteomyelitis ✓
26. flexion & supination ^{posterior}
Dislocation →
27. ^{penis} hip binding ✓
28. Hip reduction ✓
29. Shoulder dislocation ✓ Posterior (#)